VOL. 25 NO. 1

ISSN 1023-4853

JANUARY 2009



NEUROSCIENCE

CONTENTS

Original Articles	
 Headache Associated with Epileptic Seizures: Epidemiology and 	1
Clinical Characteristics	
Md Rafiqul Islam, Shamim Rashid, Sk Mahbub Alam, Hasan Zahidur Rahman	
Md Moniruzzaman Bhuiyan, Abu Nasar Rizvi, AKM Anwar Ullah	
Smoking - A Risk Factor for Ischemic Stroke	7
Md Jalal Uddin, Badrul Alam, Shahrukh Ahmed, AKM Anwar Ullah,	
MA Jabbar, Quazi Deen Mohammad	
Relation between Hydrocephalus with Vertical Dimension of the	
Suprasellar Non-pituitary Space Occupying Lesions	12
Md Atikur Rahman, Kanak Kanti Barua, M Afzal Hossain,	
Abul Khair, Mozammel Hoque	
Fluxetine in Migraine Prophylaxis - A Prospective Study	21
Sehelly Jahan, Sultana Algin	
Review Article	
Role of Strength Training on Post-stroke Hemiparesis	27
Md Shahidur Rahman, MA Shakoor, AKM Salek	
Case Reports	
Cirsoid Aneurysm of The Scalp: Report of Two Cases	34
Asifur Rahman, Moududul Haque, Ayub Ansary, M Afzal Hossain	87
Treatment of Traumatic Carotid Cavernous Fistula –	40
Experience of Three Cases in BSMMU	40
Akhlaque Hossain Khan, Mohammad Rashidul Hassan, Bazlul Karim,	
Khaled Ahmedur Rahman, Kanak Kanti Barua	
	46
 Malignant Thymoma in a patient with Myasthenia Gravis - A Case Report Abdul Kader Shaikh, Bahadur Ali Miah, Syeda Tabassum Alam, 	40
AKM Anwarullah, Anisul Haque, Rezaul Karim Khan,	
Hasan Zahidur Rahman, Md Shahidul Alam, Rafiqul Islam, Mohammad Khaled Hasan, M Aftab uddin	
wonaninau maleu nasan, w Anab uuun	

Bangladesh Journal of Neuroscience

EDITORIAL	BOARD
-----------	-------

Editor-in-Chief	:	Anisul Haque, MBBS, FCPS, FRCP, PhD
Executive Editor	:	A K M Anwar Ullah, MBBS, FCPS, FRCP
Managing Editor	:	Q Deen Mohammad, MBBS, FCPS, MD
Members	:	M A Mannan, MBBS, FCPS, FRCP
		Rashiduddin Ahmad, MBBS, FRCS, FCPS
		Ata Alahi Khan, MBBS, FRCS, FCPS
		Mohammad Afzal Hossain, MBBS, FCPS
		M A Sobhan, MBBS, DPM
		Shafiquddin Ahmed, MBBS, PhD
		Syed Wahidur Rahman, MBBS,
		FCPS

INSTRUCTION TO THE AUTHORS :

Manuscripts should

- 1. be submitted in duplicate
- 2. be typed double spaced with margins.
- 3. contain an abstract of less than 100 words.
- 4. pages should be numbered.
- 5. conform to the conventional structure of abstract, introduction, materials and methods, results, discussion and reference.
- 6. include the names and initials of authors & their posts at the time they did the work.
- 7. Reference should be numbered in the order in which that appear in the text & should follow the style of index medicus (Brit Med J 1982; 384: 1766-70).
- o Unselected papers will not be returned but authors will be acknowledged about the receipt of the papers.
- o Editors preserve the right to make some changes in the papers if needed.
- Bangladesh Journal of Neuroscience is published twice in a year. Annual Subscription Tk. 50 (Inland) US \$ 15 (Abroad).
- o **Mailing Address :** Editor, Bangladesh Journal of Neuroscience, Room 509, Department of Neurology, BSMMU, Shahbag, Dhaka, Bangladesh.

Bangladesh Journal of Neuroscience 2009; Vol. 25 (1): 1-6

ORIGINAL ARTICLES

Headache Associated with Epileptic Seizures: Epidemiology and Clinical Characteristics

MD RAFIQUL ISLAM¹, SHAMIM RASHID², SK MAHBUB ALAM², HASAN ZAHIDUR

RAHMAN¹, MD MONIRUZZAMAN BHUIYAN¹, ABU NASAR RIZVI¹, AKM ANWAR ULLAH³

Summary:

This is a cross sectional observation study conducted in the Department of Neurology, Bangabandhu Sheikh Mujib Medical University (BSMMU), Dhaka; Bangladesh from January 2007 to December 2008. Three hundred seventy six (376) epileptic patients were initially enrolled purposively as sample size which was determined by considering the prevalence rate and 170 patients fulfilled the inclusion criteria. Face to face interview was performed with а semistructured questionnaire. Mean age of the respondents was 23.44 ± 5.49 vears. It was found that most of the respondents (80%) had generalized tonic clonic seizure (GTCS), 11.2% had partial seizure. Most of the respondents (80.6%) suffered from postictal headache and rest from preictal headache. Most of the postictal headache was both sided (82.5%) and frontal headache was more frequent (48.9%). A large number of respondents (n-87) suffered moderate where as intensity of headache, ipsilateral spread of headache was more (n-81). Among preictal headache, both sided headache was common (n-28), which was more in frontal and temporal areas (84.8%). Like postictal headache, a large number of respondents (n-24) experienced moderate preictal pain.

In this study it is found that headache is very common in patients with epileptic

seizures. Seizures often triggered postictal headache with migraine features and also caused preictal migraine. Headache associated with epileptic seizures caused both sided headache in most of the cases. The comorbidity of migraine and epilepsy should receive ample clinical attention, and the headache may need specific treatment.

Introduction:

Epilepsy is common among two extreme age groups. Epidemiological studies indicate an association of headache with an increased prevalence of migraine in patients with epilepsy and vice versa¹. This association is well known but poorly understood². Patients with epilepsy often exhibit headache during the postictal period^{3,4} but preictal headache has also been less frequently encountered^{5,6}. Postictal headache is a common symptom after generalized tonic-clonic seizures^{7,8} and also occurs after complex partial seizures originating in the temporal area⁹. Patients are usually more concerned by their seizures, and headache associated with epilepsy are often neglected, not only by the patient, but also by the physician which is one of the most common complaints of epileptic patients.

^{1.} Associate Professor, Department of Neurology, Bangabandhu Sheikh Mujib Medial University (BSMMU), Dhaka, Bangladesh.

^{2.} MD Student, Department of Neurology, BSMMU, Dhaka, Bangladesh.

^{3.} Professor, Department of Neurology, BSMMU, Dhaka, Bangladesh.

Aim of the study:

To identify epidemiology and clinical characteristics of headache associated with epileptic seizures among Bangladeshi patients.

Methods:

Consecutive new adult patients aged from 18 to 36 years with active epileptic seizures attending in epilepsy clinic of neurology department of BSMMU, Dhaka were recruited for this study. We didn't found any previous data on headache associated with epilepsy among Bangladeshi patients. Frequency of seizure-associated headache was 43% in a study conducted by

Forderreuther and his colleagues⁶. We have determined sample size (n-376) by considering prevalence rate 43%. During the study period, data was collected from January to December 2008 with a semistructured pre-tested questionnaire in patients who gave written informed consent were included. The study was approved by the university ethical committee before conducting research. Patients were assessed by a neurologist to rule out secondary causes of seizures. Questions about headache in relation to seizures, side, location, spread, intensity and character of headache were asked. Inclusion criteria were the age between 1836 years with definite diagnosis of epilepsy and those who were given consent to participate in this study.

Headache was diagnosed according to the International Headache Society (IHS) criteria (Headache Classification Committee of the International Headache Society 2004). Headache was defined as chronic if present for more than 15 days per month for the previous 3 months and episodic if present less than 15 days per month. The headaches were categorised as preictal and postictal. Preictal headache was defined as headache starting not more than 24 hours prior to the seizure and lasting until the onset of a seizure. Postictal headache was defined as a headache starting within three hours after a seizure and ceasing within 72 hours after the attack. All patients were asked to grade the usual headache intensity as mild (maintaining normal activities without problems), moderate (maintaining normal activities with difficulty), severe (must give up normal activities and lie down). Data were analysed as mean, standard deviation, frequency distribution and percentage by using statistical analyses and were performed with the Statistical Package for the Social Sciences (SPSS) version 13.0.

Results:

Among 89 male and 81 female (Table-I) respondents 52.4% were within 20 years age group followed by 17.6% within 21 to 25 years and 20.0% within 26 to 30 years (Table-II). Mean (SD) age of the respondents was 23.44 ± 5.49 years. All patients were within 18 to 36 years age Prevalence range. of epileptic generalized tonic clonic seizure (GTCS) was found in 80% of cases, where as 8.8% had complex partial seizure (CPS), simple partial seizure (SPS) was in 5.9% of cases, another 5.3% was due to other causes (Figure-1). Preictal headache was reported by 19.4% of cases whereas most of the respondents suffered from postictal headache (80.6%) [Table-III] but none reported interictal headache. Clinical characteristics of the headaches are given in Table-IV.

Sex	Number	Percent
Male	89	52.4

Female	81	47.6		
Table-I				

Distribution of the respondents by sex (n-170)

Total 170 100.00

Out of all respondents 52.4% were male and 47.6% were female. Male and female ratio was 1.10:1.

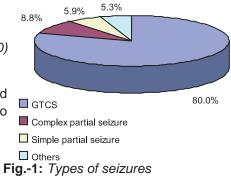

Table-II Distribution of respondents by age (n-170)				
Age (in years) Number Percent				
<u><</u> 20	89	52.4		
21-25	30	17.6		

34

80

09

170

26-30

31-35

<u>></u> 36

Total

. . ..

Table-III				
Distribution of respondents by types of				
headache (n-170)				

Headache	Number	Percent
Preictal	33	19.4
		80.6
		100.00
Postictal	137	
Total	170	

Characteristics of the ictal headache (n-170)					
Characteristics	Posticta	Postictal (n=137)		Preictal (n-33)	
	Number	Percent	Number	Percent	
Side of headache					
Right	9	6.6	2	6.1	
Left	15	10.9	3	9.1	
Both side	113	82.5	28	84.8	
Location of headache					
Frontal	67	48.9	14	42.4	
 Occipital 	23	16.8	5	15.2	
 Temporal 	47	34.3	14	42.4	
Spread of headache					
Ipsilateral	81	59.1	21	63.6	
Contralateral	56	40.9	12	36.4	
Headache intensity (VAS)					
• Mild	36	26.3	9	27.3	
Moderate	87	63.5	24	72.7	
Severe	14	10.2			

 Table-IV

 Characteristics of the ictal headache (n-170)

20.0

04.7

05.3

100.00

Characters of headache					
Pulsating	71	51.8	16	48.5	
 Pressure/tightening 	58	42.3	16.	48.5	
 Alternate pulsating /tightening 	8	5.9	1	3.0	
					3

Table-V

Distribution of the patients by accompanying symptoms in ictal headache (n-170)

Presenting symptoms*	Postictal (n-137)		Preictal (n-33)	
	Number	Percent	Number	Percent
Worsening on activity	39	28.5	20	60.6
Photophobia	47	34.3	7	21.2
Phonophobia	32	23.4	17	51.5
Vomiting	41	29.9	4	12.1
Nausea	84	61.3	15	45.5

* Multiple responses

Postictal headache:

Of the 137 patients in this group, the headache was graded (Table-IV) as mild in 36 (26.3%), moderate in 87 (63.5%) and severe in 14 (10.2%) patients. One hundred and thirteen (113) respondents suffered both sided headache, in which frontal headache was found among 48.9% of respondents followed by more than 34% faced temporal headache. Ipsilateral headache was found more than contralateral headache (59.1% vs. 40.9%). Respondents experiencing postictal pulsating headache was in 51.9% of cases, where as 42.3% had pressure or tightening and only 5.9% suffered alternate pulsating or tightening characters of headache.

Preictal headache:

Thirty three (33) respondents had preictal headache (Table-IV) which was categorised as mild in 27.3% and moderate in 72.7% of cases. Twenty

eight (28) respondents were suffered both sided headache, in which frontal and temporal headache was more (84.8%) than occipital headache (15.2%). Ipsilateral headache was found more than contralateral headache (63.6% vs. 36.4%). Most of the respondents suffered pulsating and pressure or tightening nature of headaches (n-32) where as, only one respondent faced alternate pulsating and tightening nature of headache.

Among 137 respondents (Table-V) with postictal headache, 28.5% had worsening during activity, 34.3% had photophobia, 23.4% had phonophobia, 29.9% had vomiting and 61.3% had nausea. While, among 33 respondents (Table-V) with preictal headache, it was found that in 60.6% cases there was worsening of headache during activity, 21.2% had photophobia, 51.5% had phonophobia, 24.2% had vomiting and 45.5% had nausea.

Discussion

Age range of the respondents was from 18 to 36 years where mean (\pm SD) was 23.44 \pm 5.49 years. In one study, average age was found 35.2 years⁶ and in another study, mean age of the study population was 24 \pm 11.9 years⁹, which is consistent with the present study.

In the present study 80.0% had GTCS, 8.8% had CPS, 5.9% had SPS and 5.3% had some other types of seizures. KaraaliSavrun F et al identified 6.66% had SPS,

22.22% had CPS, 22.22% had CPS+ GTCS, 29.62% had secondarily GTCS, 14.81% had primary GTCS and 4.44% had primary nonconvulsive seizure (NCS) among the study subjects⁹.

We found incidence of postictal headache in 80.6% of cases among our study subjects. One study mentioned 26% of patients with postictal headache¹⁰ and it was reported 44% in another study¹¹. Postictal headache was also found 41-43% in some other studies^{5,7,12}. Forderretuther et al. also mentioned that 47(43%) out of 110 consecutive patients suffered headache associated with epileptic seizures and majority of them (n-43) had exclusively postictal headache⁶. The present study also showed the similar findings.

In this study more than 19% of preictal headache patients presented with epileptic seizure. In a study among 100 consecutive patients with pharmacologically refractory partial epilepsy, reported preictal headache in 11% cases¹³. Another study of mentioned preictal headache occurred in 10% of the respondents¹⁰.

Both sided postictal headache (82.5%) was found in most of our respondents

which also matched with another study which was 76%6. It was observed that frontal (48.9%) and temporal (34.3%) headache were more common whereas, ipsilateral (59.1%) spread of headache was observed in large number of respondents. In our study, more than 63% suffered moderate intensity of headache where as in one study among 48 patients of postictal headache mentioned moderate intensity of headache in 29% of cases¹¹. The study also revealed 25% of mild and 38% of severe intensity headache which was similar with our findings.

Several researchers⁴⁻⁷, have pointed out that the postictal headache has similar characteristics like migraine such as pounding pain and accompanying nausea, photophobia and phonophobia in a significant proportion (41–56%) of patients.

In the present study among the respondents with postictal headache 28.5% had worsening of headache with activity, 34.3% had photophobia, 23.4% had phonophobia, near about 30% had vomiting and more than 61% had nausea. Out of all respondents with preictal headache 60.6% had worsening with activity, over 21% had photophobia, 51.5% had phonophobia, 12.1% had vomiting and 45.5% had nausea. Leniger T et al. stated symptoms associated with seizure headache which was phonophobia in 83 (72%), hemicrania in 52 (45%), throbbing pain in 42%, photophobia in 41%, nausea in 41% and vomiting in 21% of cases⁵. The present study also showed nearly similar result.

Limitations of study: It was a cross sectional study, we couldn't compare with control groups. The sample size was small and was not representative. We did not performed cooperative analysis with the present data. Time constraint was another limitation for this study.

Conclusion:

Patients with epilepsy often suffer from troublesome headaches that may contribute to a reduced quality of life. Postictal headache is common; preictal headache is less common. There is a strong association between headache and seizures. This comorbidity is important, as headaches often receive less attention than the more acute and dramatic symptoms of seizures. The results of the present study

5

revealed the frequency of epilepsy related headache in our epileptic population and the frequency of accompanying symptoms of epilepsy related headache. This study also showed the characteristics of epilepsy related headache which could help to conduct a study with larger sample size to confirm our findings.

References

- Leniger T, von den Driesch S, Isbruch K, Diener HC, Hufnagel A. Clinical characteristics of patients with comorbidity of migraine and epilepsy. Epilepsia 2003; 43: 672-7.
- Yankovsky AE, Andermann F, Bernasconi A. Characteristics of headache associated with intractable partial epilepsy. Epilepsia 2005; 46(8): 1241-5.
- Karaali-Savrun F, Göksan B, Yeni SN, Ertan S, Uzun N. Seizurerelated headache in patients with epilepsy. Seizure 2002; 11:67–9.

- Leniger T, Isbruch K, Driesch S,Diener HC, Hufnagel A. Seizureassociated headache in epilepsy. Epilepsia 2001; 42:1176– 9.
- Bernasconi A, Andermann F, Bernasconi N, Reutens DC, Dubeau F. Lateralizing value of peri-ictal headache: a study of 100 patients with partial epilepsy. Neurology 2001; 56: 130–2.
- Forderreuther S, Henkel A, Noachtar S, Straube A. Headache associated with epileptic seizures: epidemiology and clinical characteristics. Headache 2002; 42:649–55.
- Schon F, Blau JN. Post-epileptic headache and migraine. J Neurol Neurosurg Psychiatry 1987; 50:1148–52.
- Schachter SC, Richman K, Loder E. Self-reported characteristics of postictal headaches. J Epilepsy 1995; 8:41–3.
- Karaali-Savrun F, Göksan B, Yeni SN, Ertan S, Uzun N. Seizurerelated headache in patients with epilepsy. Seizure 2002; 11: 67–9.
- Ito M, Nakamura F, Honma H, Takeda Y, Kobayashi R, Miyamoto T, et al. Clinical factors associated with postictal headache in patients with epilepsy. Acta Neurologica Scandinavica 2000; 102: 129-31.
- Syvertsen M, Helde G, Stovner LJ, Brodtkorb E. Headache add to the burden of epilepsy. J Headache Pain 2007; 8: 224-30.
- 12. Ito M, Schachter SC. Frequency and characteristics of interictal

headaches in patients with epilepsy. J Epilepsy 1996; 9: 83-6.

13. Yankovsky AE, Andermann F, Mercho S, Dubeau F, Bernasconi A. Preictal headache in partial epilepsy.

Neurology 2005; 65(12): 1979-81.

lasting for more than 24 hours or leading Bangladesh Journal of Neuroscience 2009; Vol. 25 (1): 7-11

Smoking - A Risk Factor for Ischemic Stroke

MD JALAL UDDIN¹, BADRUL ALAM², SHAHRUKH AHMED³, AKM ANWAR ULLAH⁴,

MA JABBAR⁵, QUAZI DEEN MOHAMMAD⁶

Abstract:

This case control observational study was conducted in Neurology Department of Dhaka Medical College Hospital (DMCH) to determine the relation of smoking with ischemic stroke. Fifty cases & 50 controls were selected following certain inclusion & exclusion criteria. The results of the study showed that mean age of ischemic stroke was 63.58 + 10.22 years. Ischemic stroke was more common in male (M:F=2.57:1). Majority of the ischemic stroke patients came from middle economic class. Habit of smoking was equally present in case & control groups (54% & 52% respectively). However duration of smoking was significantly longer (P< 0.01) in ischemic stroke patients (35.26 ± 9.97 years.) than the control group (24.12 \pm 7.32 years.). The number of cigarette sticks smoked per day was 15 ± 1.2 in stroke patients and 6 ± 1.5 in the control group with a significant difference between them (P< 0.01). Longer duration & increased number of cigarettes smoked per day were significantly associated with ischemic stroke (P< 0.01 & P< 0.0 1).

Introduction:

to death of the patient with no apparent cause other than that of vascular origin¹. Stroke has modifiable risk factors like diabetes hypertension. mellitus. dyslipidemia, obesity & smoking².

Stroke is the third common cause of

death in the developed countries. It is also an important cause of mortality and

morbidity in our country. Stroke has been

defined as focal, at times global,

neurological deficit of sudden onset

Successful modification of these risk factors may play important role in primary or secondary prevention of stroke. Smoking is a common personal habit among

Bangladeshi people. It is an important cause of atherosclerosis³. The present study was conducted to see the prevalence of smoking & it's role in ischemic stroke patients.

Methods & Materials:

This was a case control study conducted in the Neurology department of DMCH from January 2005 to March 2006. Cases were ischemic stroke patients admitted in Medicine & Neurology units of DMCH proved by computerized tomography (CT) scan of brain. Controls were age & sex matched healthy volunteers from the community. Fifty cases & 50 controls were selected randomly following inclusion & exclusion criteria.

Inclusion criteria: Age above 40 years, first attack of stroke, patient admitted within 7 days of onset of illness & those who or their legal attendant gave consent to be included in the study.

was set at 0.05 level & confidence interval at 95%.

Results:

The mean age of ischemic stroke was 63.58 ± 10.22 years (Table- V). Majority

- 2. Associate Professor. Department of Neurology, Dhaka Medical College & Hospital (DMCH), Dhaka.
- 3. Professor, Department of Neurology, MMCH, Mymensingh.
- 4. Professor, Department of Neurology, Bangabandhu Sheikh Mujib Medical University (BSMMU),
- 5. Professor & Head, Department of Community Medicine, Dhaka Medical College, Dhaka.
- 6. Professor & Head, Department of Neurology, DMCH, Dhaka.

Exclusion criteria: Age below 40 years, focal neurological deficit due to other cause like vasculitis, infection & intracranial space occupying lesion (ICSOL), those who did not give consent.

Dhaka.

The variables included in the study were age, sex, economic status, presence of smoking habit, duration of smoking & amount of cigarattes smoked per day. Detailed history taking and clinical examination were done. Some relevant investigations were also done. Data were analyzed with the help of computer using SPSS (Statistical package for social science). Statistical significance (80%) of patients belonged to the age group of 59 to 79 years (Table- II). Seventy two percent of the ischemic stroke patients were male & 28% female. Most of the patients (80%) came from middle class income group

(Table-III). Fifty four percent of the cases and 52% of the control were smoker (TableIV). Mean duration of smoking in the case and control groups was $35.26 \pm$ 9.9 years and 24.12 + 7.32 years respectively (TableV). The average number of sticks of cigarettes smoked per day was 15 ± 1.2 in case group and 6 ± 1.5 in the control group.

Га	h	ما	-1
a	υ	IE	-1

Age in yea	rs Study G	Study Group		df	P value
	Case	Control			
40-49	46.33 ± 1.53	44. 33 ± 1,16			
50-59	54.60 ± 2.85	53.87 ± 2.59			
60-69	62.73 ± 3.06	61.13 ± 1.60	0.226	98	0.822
70-79	71.50 ± 2.42	72.50 ± 2.72			
80-89	80.71 ± 1.89	81.71±12.36			
Total	63.58 ± 10.22	63.10 ± 11.01			

Comparison of age between case and control groups.

The mean age of ischemic stroke patients was 63.58 ± 10.22 years.

Table-II	
Age and sex distribution among case and control group	О

Age in Years

Study group

^{1.} Assistant Professor, Department of Neurology, Mymensingh Medical College & Hospital (MMCH), Mymensingh.

	Case		Control		
	Male (%)	Female (%)	Male (%)	Female (%)	
40-49	2(4)	1 (2)	2(4)	1(2)	
50-59	12 (24)	3(6)	12 (24)	3(6)	
60-69	8(16)	7(14)	8(16)	7(14)	
70-79	8(16)	2(4)	8(16)	2(4)	
80-89	6(12)	1(2)	6(12)	1(2)	
Total	36(72)	14(28)	36(72)	14(28)	

72% of the stroke patients were male and 28% were female. Male: Female ration was 2.57:1. Eighty percent of the stroke patients were between the ages of 40-79 years.

0 71	I.	Table-III	0	5		
Economic status of cases and controls						
Economic Status	Case (%)	Control (%)	χ^2 value	df	P value	
Upper	6(12)	4(8)				
Middle	40(80)	38(76)	1.785	2	0.410	
Lower	4(8)	8(16)				
Total	50(100)	50(100)				

Most of the patients (80%) of ischemic stroke came from middle economic class while 12% were of low and 8% were of high economic class.

Table-IV Comparison of smoking habit between case and control groups.								
	Smoker (%) N			χ^2 value	df	P value		
Case	27(54)	23(46)	50(100)					
Control	26 (52)	24(48)	50(100)	0.04	1	0.841		
Total	53(53)	47(47)	100(100)					

Fifty four percent of ischemic stroke patients and 52% of the controls were smoker. There was no significant difference between the two groups regarding the presence of smoking habit (p>0.05).

Table-V Comparison of duration of smoking between case and control groups.						
Group	bup Mean duration of t value df p smoking in years. value					
Case (n - 27)	35.26 ± 9.97		4.623	51	0.001	
Control (n - 26)	24.12 ± 7.32					

Mean duration of smoking in the case and control groups was 35.26 ± 9.7 years and 24.12 ± 7.32 years respectively. There was significant difference between the two groups regarding the duration of smoking habit (P< 0.01).

Comparison of daily cigarette smoking between case and control groups						
Group	Mean number of sticks smoked per day.	t value	df	p value		
Case (n - 27)	15 ± 1.2	24.17	51	0.001		
Control (n - 26)	06 ± 1.5					

Table-VI

The average number of sticks of cigarette smoked per day was 15 ± 1.2 in case group and

 6 ± 1.5 in the control group.

Discussion

Smoking has been found to be an important risk factor for ischemic stroke⁴. It is a risk factor for chronic obstructive airway disease, lung cancer, carcinoma esophagus, coronary heart disease, peripheral vascular disease & ischemic stroke⁵. This study was conducted to see the smoking habit of patients with ischemic stroke & to find any association of smoking with ischemic stroke. The results showed that the mean age of stroke patients was 63.58 ± 10.22 years. Previous two studies^{4,6} showed mean age of ischaemic stroke patients were 55.56 ± 13.14 years and 59.61 ± 13.20 years respectively. Most of the patients in this study belonged to the age group of 5th & 6th decade (60%). The mean age of ischemic stroke in this study is higher than previous studies. The mean age of ischemic stroke is increasing in our country due to increased life expectancy because of improvement in education, public awareness & improved health care facilities. Male: female ratio of ischemic stroke patients in this study was 2.57:1 indicating that ischemic stroke is a male predominant disease. The male: female ratio in previous two studies^{6,7}

higher (8.9:1.1 & 8.56:1.44 was respectively). The cause of higher prevalence in male in addition to other factors may be that female patients with ischemic stroke get less admitted in hospital due to religious grounds, less number of allocated beds for female & less attention by the family. Eighty percent of ischemic stroke patients in this study came from middle economic class. This result does mean that ischemic stroke is more common in middle class people. This hospital based study may not reflect association of economic status with ischemic stroke. Patients of ischemic stroke with higher economic status usually seek health service in private hospital or clinics on payment in a better environment while poor people usually avail government health care facilities free of cost. Previous two hospital based studies^{6,7} showed that 57% & 61% patients of ischemic stroke came from middle economic class. The present case control study revealed that 54% of cases & 52% of controls were smoker indicating that smoking is a common habit in Bangladeshi people. Mere presence of smoking habit showed no significant association with ischemic stroke (p>0.05). However duration of smoking & amount of smoking showed significant relation. The mean duration of

smoking in ischemic stroke patients was 35.26 ± 9.97 years which was longer than the control

group (24.12 ± 7.32 years). Longer duration of smoking showed significant association with ischemic stroke (p<0.01), because prolonged & heavy smoking have cumulative effect in causing atherosclerosis & ischemic stroke. Chronic smoking increases fibrinogen, platelet adhesiveness & increases blood viscosity and reduces blood flow contributing to pathogenesis of ischemic stroke8. The number of cigarette sticks smoked per day in the case group was 15±1.2 while it was 6 ± 1.5 per day in the control group. There was significant difference between the two groups regarding the amount of smoking per day (P< 0.01). A previous long term prospective study revealed that daily cigarette smoking increases the risk of fatal stroke three & half times i.e. an increased risk was found in relation to increased consumption⁹. This finding is supported by a other study¹⁰. The relative risk of stroke in a heavy smoker (>40 cigarettes/day) was twice than that of light smoker (<10 cigarettes/day). The stroke risk reduced significantly after cessation of smoking for 2 years & was at the level of nonsmoker after cessation of smoking for 5 years¹⁰.

References

- Hantano S. Experience from a multicentre stroke register. Brll. WHO, 1976; 54:641-33.
- Allen CMC, Lueck CJ, Dennis MS. Neurological disease. In: Boon NA, College NR, Walker BR, Hunter JAA editors. Davidson's Principle &

Practice of Medicine; 20th editon Churchill Living Stone. Elsevier, Edinburg; 2005: pp. 1200-02.

11

10

- Frederick IS. Blood vessels. In: kumar V, Abbas AK, Fausto N. Robin and Cotran pathologic basis of disease. 7th edition, Elsevier, Philadelphia; 2004: pp. 511-25.
- 4. Khan MRK. Relationship between blood lipids, lipoprotein and ischemic stroke (Thesis), BSMMU, Dhaka, Jan. 2000.
- Kumar P, Clark M. Respiratory disease. Kumar & Clark Clinical Medicine. 5th edition. WB Saunders, London; 2002: pp. 850-60.
- Alam B, Habib M, Qurashi FA. Haque B. Haque A, Mohammed QD. Strokeevaluation of risk factors. Bangladesh Journal of Neuroscience 1999; 19(1/2): 14-8.
- Bhuiyan MM, Rahman HZ, Islam MR, Ullah AKMA, Haque AKMA, Four years Evaluation of stroke patients in stroke clinic. Bangladesh Journal of Neuroscience 2004; 20(2): 50-5.
- Sacco RL, Benjmin EJ, Broderick JP, Mark D, Easton JD, Feinberj. Risk factors of stroke. Stroke 1997; 28: 1507-17.
- Haheim LL, Holme I, Jerrnann IH, Leren P. Smoking habit & risk of fatal stroke: 18 years follow up of the Oslo study. J Epidemiol Community Health 1996; 50 (6): b21-b24.

 Wolf PA, Agostino RBD, Kannel WB, Bonita R, Belanger AJ. Cigarette smoking as a risk factor for strokeThe Framingham Study. JAMA 1998 259 (7): 254-60. disfigurement^{3,5,6}. These lesions present as an innocuous looking subcutaneous scalp lump or a large, grotesque, pulsatile mass with a propensity to massive hemorrhage⁴. Various

Bangladesh Journal of Neuroscience 2009; Vol. 25 (1): 34-39

CASE REPORTS

Cirsoid Aneurysm of The Scalp: Report of Two Cases

ASIFUR RAHMAN¹, MOUDUDUL HAQUE¹, AYUB ANSARI¹, M AFZAL HOSSAIN² Abstract treatment options that have been

Cirsoid aneurysms of the scalp are a type of arteriovenous malformation of the scalp and are rarely encountered in neurosurgical practice. Different modalities of investigations to diagnose and different options to treat them are described in the literatures. They are difficult to treat in the sense that they have a high rate of recurrence as well as have higher complication rate in the form of skin necrosis at the site of surgery. Here we are presenting two cases of cirsoid aneurysms of the scalp that we have treated at the department of Neurosurgery, Bangabandhu Sheikh Medical University, Mujib Dhaka, Bangladesh of which one developed button hole skin necrosis following surgery. We are presenting the cases for their rarity with literature review.

Introduction

Cirsoid aneurysms, a variant of arteriovenous malformations (AVM) of the scalp are rare vascular lesions and are infrequently encountered in neurosurgical practice¹⁻⁴. They are notoriously difficult lesions to manage because of their complex vascular anatomy, high shunt flow and cosmetic

¹, AYUB ANSARI¹, M AFZAL HOSSAIN² treatment options that have been adopted to treat these lesions include: surgical excision, ligation of feeding vessels, transarterial and transvenous embolization, injection of sclerosant into the nidus and electro thrombosis^{1,4,6}. A proper diagnostic evaluation is essential for the successful management of these lesions⁵.

Case Reports

Case 1: A 37 year old male presented with a gradually increasing pulsatile soft swelling in the left fronto-parietal region for one and a half year that developed following a blunt trauma on that region three years back. The swelling was tender and he also complained of generalized headache for about one year. He was very anxious about the disfiguring swelling. He also had one episode of profuse haemorrhage from the swelling following a trivial trauma to it. On examination the swelling was soft, compressible, pulsatile, felt like a bag filled with worms and was warmer than the surrounding areas. There was a healed ulcer on it. The left superficial temporal artery (STA) was dilated and tortuous. There were some other engorged vessels around the swelling

(Fig 1). On auscultation it had bruit. CT scan of head revealed a soft tissue mass in the left fronto-parietal region with dilated vascular channels in it (Fig 2). It had no intracranial extension. MRA

revealed no abnormality of the intracranial vessels. All his blood pictures and biochemical parameters were within normal range. We excised the lesion totally with a large horse-

^{1.} Assistant Professor, Department of Neurosurgery, Bangabandhu Sheikh Mujib Medical University (BSMMU), Shabhag, Dhaka, Bangladesh.

^{2.} Professor and Chairman, Department of Neurosurgery, Shabhag, Dhaka, Bangladesh.

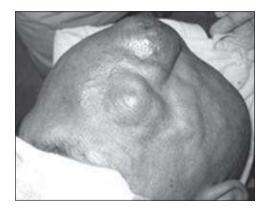

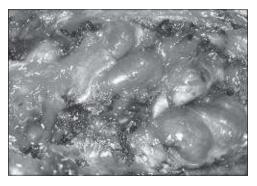

Fig.-3: Peroperative picture of case 1

Fig.-1: Preoperative picture of the patient showing dilated worm like vessels in the of case 1 showing the swelling and dilated scalp.

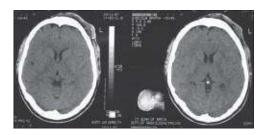

Fig-2: CT scan of head of case 1 showing soft tissue mass with dilated vascular channels.

tortuous vessels.

shoe shaped skin incision. After skin incision we identified the left STA and ligated it after securing it with sutures to diminish the blood flow to the nidus. There were numerous dilated vascular channels in the subcutaneous fatty layer that also involved the pericranium to some extent (Fig 3). All the vascular channels were excised by meticulous dissection and bipolar coagulation. Postoperatively he developed a button hole necrosis which was repaired with skin graft later on (Fig 4). Till ten months of follow-up he was doing well without any

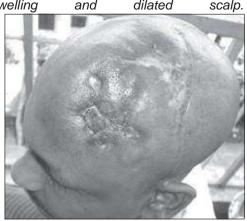

recurrence. After that he was lost to follow-up.

Fig.-4: Postoperative picture of case 1 showing healed scalp after skin graft on the button hole necrosis.

Case 2

A 21 year old male presented with a mass on the left frontoparietal region for about seven years, which was like a small nodule in the beginning and started to grow larger for the last one year following a blunt trauma to head on that region to become a disfiguring mass now. On examination the swelling was soft, compressible, had the feeling like a bag of worms. The skin over it was unhealthy and fixed to it but was free from the underlying bone. It was well

the scalp having high vascular flow mimicking an arteriovenous fistula that had two feeders from both the STAs and three

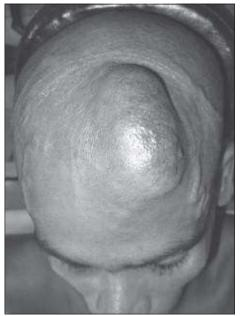

Fig.-5: Preoperative picture of case 2 showing the cirsoid aneurysm with dilated and tortuous bilateral STA

to four indistinct drainers. We planned to dissect it out from the scalp. Accordingly

pulsatile having bruit on auscultation. Both the superficial temporal arteries (STA) were dilated and tortuous (Fig.-5). As the patient was poor, so only a duplex doppler ultrasonography was done and that revealed a cystic lesion over the left frontal region of the skin flap. Postoperatively the skin healed well without any necrosis (Fig 6). The patient is still under follow-up without recurrence or any complication for the last seven months.

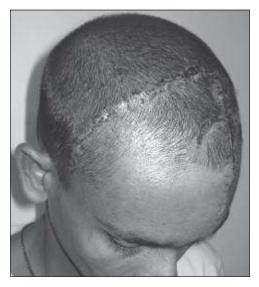

Fig.-6: Post-operative picture of case 2 showing disappearance of the aneurysm and good healing of the scalp.

Discussion

we proceeded with a bicoronal skin incision and started to dissect it out meticulously. But eventually we found that the dilated and tortuous vascular channels were so superficially placed near the skin that we decided to excise the swelling along with the skin. And we did so with an elliptical incision saving the vascularity of the rest of

36

The vascular malformation of the scalp is abnormal arteriovenous an communication situated within the subcutaneous fatty layer of the scalp with the feeding arteries derived from the vessels supplying the scalp. Cirsoid aneurysms are discussed in the literature under various titles. Virchow believed them to be tumours of blood vessels and called them racemose aneurysms. Dupuytren considered them to be arterial varices, while according to Virchow, it was Breschet who suggested the term cirsoid from the Greek "kirsos" meaning varix because of the characteristic variceal dilatation of the draining veins in 1833. Various names being used to describe this vascular malformations of the scalp include arterial angiomas, aneurysms bv anastomosis, aneurysma serpentinum, plexiform angioma, arteriovenous fistula and arteriovenous malformation^{1,4,7.}

of Arteriovenous The genesis Malformations (AVMs) is faulty differentiation of the primitive vessel complex. As a result of abnormal haemodynamics thev become progressively dilated and tortuous. The arterial system that supplies an AVM frequently is multiple and complex. The main sources of blood supply to the scalp are located in the subcutaneous tissue and originates from the external carotid, occipital and supraorbital arteries. The superficial temporal artery is frequently involved in traumatic cirsoid aneurysm due to its long unprotected course^{1,3,4}. In our patient of case 1 the

left STA and in case 2 both the STAs were the main feeders to supply the nidus. We could not identify the drainers well with our limited facilities of investigations. The location of scalp arteriovenous fistulas is roughly evenly distributed among the frontal, temporal, parietal and occipital regions^{3,4}. Both the our cases had the nidus in the left frontoparietal regions which is one of the commonest sites. The etiology of these lesions is still controversial. However, it is generally accepted that it may be either of congenital or traumatic origin. About 10 to 20% of scalp arteriovenous malformations develop following penetrating or nonpenetrating trauma to the scalp. Some authours believe that inflammation plays a prominent role in their production^{1,4,7}. In case 1 the aneurysm definitely developed following a trauma. But in case 2 it seems that it might be a congenital one which was not noticed before until it started to grow larger. Trauma seems to be an inciting factor that caused the rapid growth later.

Most of the patients reported in the literature had a history of progressive increase in the size of the lesion and had become symptomatic in the third decade of life⁴. Our first patient presented in his fourth decade. However, the second patient presented in his third decade. Clinically the aneurysm is easily diagnosed. Beneath the bluish tinged skin, the cirsoid aneurysm appears as an irregular, diffuse, elevated mass which is not only soft but easily compressible. There are usually visible pulsations, and a thrill synchronous with the arterial beat can be palpated. A bruit can be heard on auscultation over the aneurysm. The impression imparted to the examining hand is that of a mass of worms7. Lesions of both the patients were

pulsatile, had bruit on auscultation, felt like bags of worms and were soft and compressible. The clinical manifestations relate primarily to the size of the fistula, and they can cause headaches, excessive bleeding when traumatized, epilepsy, tinnitus, and deformity^{4,7,8,9}. The first patient had profuse haemorrhage once following a trauma to the lesion and had generalized headache. Both the patients had complained of disfigurement by the lesion and the engorged dilated vessels around the lesion.

The radiological findings are important for patient management. The different modalities for diagnosis are CT, MRI, MRA, digital subtraction angiography (DSA) and duplex doppler ultrasound studies. DSA is the gold standard for diagnosing these lesions. The feeders and the drainers are well visualized in DSA and is very helpful to plan the surgery^{3,8,10}. Magnetic resonance angiography can show the feeders of the malformation well, but it can not define the draining veins satisfactorily⁵. For case 1, we did CT scan of head that revealed a soft tissue swelling over the left frontoparietal region with multiple dilated vascular channels with no intracranial extension. His MRA showed normal intracranial vessels and the extracranial vessels were not delineated. In case 2, we only did duplex doppler ultrasound study and that was sufficient enough to reveal the characteristic nature of the lesion with delineation of the feeders from both the STAs.

Management of scalp arteriovenous malformation is difficult because of its high shunt flow, complex vascular anatomy and cosmetic problems^{3,4}. The indication of treatment includes cosmetic

relief of the pulsatile mass, prevention of hemorrhage and other symptoms such as headache and tinnitus. The treatment options include surgical excision, ligation of feeding vessels, transarterial and transvenous embolization, injection of into the nidus sclerosant and electrothrombosis^{1,4,6}. Surgical excision is the most common and successful dealing with method of scalp arteriovenous malformation^{2,4,7}. We did surgical excision in both the cases. Various techniques have been used to control the hemorrhage during surgery including percutaneous sutures of the feeding vessels, interlocking suture along the line of incision, and use of tourniquet and intestinal clamp over the base of the flap⁴. For prevention of

38

haemorrhage during surgery we secured and ligated the feeders just after the skin incision - the left STA and both the STAs for case 1 and case 2 respectively.

Conclusion

Although, it carries some risk from severe haemorrhage and a tendency for the occurrence of necrosis of skin at the site of surgery, surgical resection seems to be the most effective treatment with complete surgical removal and good cosmetic result is feasible in patients of cirsoid aneurysms.

References

- Corr PD. Cirsoid aneurysm of the scalp. *Singapore Med J* 2007; 48(10): 268-9.
- Gurkanlar D, Gonul M, Solmaz I, Gonul E. Cirsoid aneurysms of the scalp. *Neurosurgical Review* 2006; 29(3): 208-12.
- 3. Muthukumar N, Rajagopal V,

Manoharan A V Durairaj N. Surgical Management of Cirsoid Aneurysms Acta Neurosurgica 2002; 144(4): 34956.

- Shenoy SN, Raja A. Scalp arteriovenous malformations. Neurology India 2004; 52(4): 478-81
- Chakraborti KL, Kumar S, Tripathi RP, Mehta N. Conventional and magnetic resonance angiographic evaluation of cirsoid aneurysm. *Neurology India* 1998; 46(1): 44-7.
- Heilman CB, Kwan ES, Klucznik RP, Cohen AR. Elimination of a cirsoid aneurysm of the scalp by direct percutaneous embolization with thrombogenic coils: Case report. *J Neurosurg* 1990; 73(2): 296-300.
- Grimes OF, Freeman NE. Cirsoid Aneurysm of the Scalp: Report of a case. Annals of Surgery 1949; 129(1): 123-30.
- Baysefer A, Gonul E, Gan E E, Akay K M, Beduk A. Seher N. Cirsoid aneurysms of the scalp. *European Journal of Plastic* Surgery 1998; 21(1): 48-50.
- Elkin D C. Cirsoid Aneurysm of the Scalp. Annals of Surgery 1946; 123(4): 591- 600.
- Cho HR, Jeon BC, Lee HD. Traumatic Cirsoid Aneurysm of the Scalp Diagnosed by Doppler Ultrasonography: Case Report. J Korean Neurosurg Soc 2002; 31(3): 274-7.

REVIEW ARTICLE

Role of Strength Training on Post-stroke Hemiparesis

SHAHIDUR RAHMAN, MA SHAKOOR, AKM SALEK

Summary

Stroke is the leading cause of activity limitation and participation restriction all over the world and weakness presents a more serious compromise to movement and function in poststroke hemiplegia than spasticity. In this article we have gone through publications on functional consequences of poststroke paresis and effect of resistance training in effective stroke rehabilitation and reviewed the clinical and functional phenomena of paresis in stroke survivors, effects of highresistance training on improvement of strength and functional capacity. By examining the various facets of weakness. we can understand the specific nature of motor impairment and can identify potential strategies to mitigate iť s effects. functional participation improvement and in activities. The specific aims were to emphasis the importance of strength training in the functional improvement of patients suffering from stroke with paralysis.

Introduction

Stroke is a leading cause of long-term disability in the western world, with a prevalence of approximately 900 per 100,000 persons. Because of remarkable development in the acute management of stroke, the majority of patients now survives and recovers, experiencing only a modest decrease in life expectancy¹. In Bangladesh we do

not know the actual prevalence and impact of stroke but it may approximate or exceed the statistics of the western world. During the last decade, the number of stroke survivors has increased 30 percent worldwide. As a result considerable number of stroke survivors present with partial to complete loss of function and social burden. Though the incidence of stroke doubles with each decade beyond 60 years of age, the incidence of stroke has increased dramatically in younger individuals in the recent years². This changing landscape for persons surviving stroke underscores the critical importance of providing effective rehabilitation with the potential to optimize recovery of function, minimize disability and long-term enable functional independence so that quality of life and employment is ensured. In a poor country like Bangladesh the socioeconomic burden of disabled stroke survivors is much higher.

The sequelae of stroke: The sequelae of stroke are multifactorial and depend heavily on the mechanism, extent, and location of the vascular lesion. The primary concern addressed in physical rehabilitation is restoration of the requisite motor function to perform the myriad of tasks encountered in daily life. These tasks range from grasping, reaching, and manipulation to more

physical demanding transitional movements and complex coordinated

Associate Professors, Department of Physical Medicine and Rehabilitation, Bangabandhu Shiekh Mujib Medical University, Shahbag, Dhaka.

movements, such as locomotion. Common to these motor tasks is control of muscular force, which becomes compromised with central nervous system damage and manifests as impaired intersegmental coordination, hyperreflexia or spasticity, and unilateral weakness³.

Traditional perspectives: Spasticity presented the most significant limitation to recovery of normal motor function. Physical exertion was clinically observed to exacerbate spasticity. Therapeutic activities using forceful contractions became restricted for persons with nervous system injury. One prominent approach to treatment of adult hemiplegia thus centered on the concept of managing muscle hypertonia. The general goal of neurorehabilitation treatment is to focus on improving control, and especially the quality of movement. Meta-analyses that examined the effects of commonly used interventions for rehabilitation of both the upper and lower limb in poststroke hemiplegia reported a lack of compelling evidence that any of the existing approaches to neurorehabilitation have demonstrated superior efficacy for promoting recovery of motor function^{4,5}.

Resistance training: Currently emerging evidence suggests that paresis may be directly responsible for function^{6.7,8}. compromised motor Positive effects of resistance exercise have been demonstrated in persons with poststroke hemiplegia, and in some cases, concomitant influences on performance of functional tasks have

been observed. High-intensity activities, including resistance training, could form an important component of rehabilitation programs for persons with poststroke hemiplegia.

Role of agonists and antagonists in functional improvement:

Weakness following stroke is referred to as either hemiparesis (mild to moderate degree of weakness) or hemiplegia (severe or complete loss of motor function) on one side of the body. However, evidence is now emerging that weakness also occurs on the ipsilesional side (traditionally termed the "nonparetic"), within a short time frame postacute stroke⁹. In the literature, poststroke weakness has been described not only as impaired force magnitude¹⁰ but also as a more broadly defined phenomenon, including slowness to produce force, a rapid onset of fatigue¹⁴, an excessive sense of effort^{11,12} and difficulty with producing force effectively within the context of a task¹⁵. Throughout this review, we use the term "poststroke weakness" to include all aspects of weakness following stroke.

Cocontraction of antagonist muscles has also been found to interefere with force magnitude, rate of force production, and intersegmental coordination by acting as an "antagonist restraint"¹⁶. Significant impairment of agonist activation has been demonstrated in the paretic limb^{7,17}. Such observations lead predictably to questions of whether and how agonist activation can be improved and whether such improvement in physiologic function leads to clinically and functionally important differences in motor performance.

Poststroke paresis and functional impairment:

Poststroke hemiplegia is associated with significant impairments of motor function that are believed to compromise activity of daily living (ADL) performances and lead to loss of independence. However, a direct causal relationship between strength or weakness and motor function has not been established. Traditionally, a strong bias has existed against quantifying strength in hemiplegic persons. As a result, the majority of clinical research in this population has focused on outcome measures at the activity and participation levels¹⁸. Bohannon and Andrews observed that gait performance in 17 hemiparetic persons was significantly correlated with knee extensor torque but not with spasticity and knee extension muscle performance measured either isometrically or isokinetically correlated velocity¹⁹. significantly with gait Nakamura and co-workers also observed that spasticity was unrelated to locomotor impairments^{20,21}. Isokinetic knee extension strength in the paretic limb was strongly associated with selfselected walking speed (SSWS). Lindmark and Hamrin observed a moderate relationship between SSWS and either motor scores or knee extension torque, which improved in predictive power when examined in a multivariate statistical model²². Pohl and co-workers observed that the combination of peak isometric knee

extension force and rate of force acquisition explained a significant 12 percent of variance related to gait speed in hemiparetic adults²³. When plantar flexion strength was added to the model, its explanatory power increased such that it became possible to predict maximal gait speed²⁴. Each of the investigations just described focused on isolated muscle groups or actions. However, functional movement involves simultaneous activation and coordination of multiple muscles. This disparity may contribute in part to failure to demonstrate a direct relationship between strength and function²⁵.

Strengthening Exercise Induced Neurological Recovery.

Because poststroke weakness involves both neural and muscular changes, it seems appealing to suggest an analogy with other physiological conditions, such as aging, for which very clear benefits of strength training have been demonstrated²⁶. Currently, available evidence regarding strengthening in hemiplegia indicates that significant strength gains are attainable in persons with poststroke hemiparesis at acute, subacute, and chronic stages of recovery²⁷⁻²⁹. However, the physiological mechanisms responsible for these therapeutically induced improvements have not been demonstrated. Strengthening exercises may influence neural drive at either the supraspinal or spinal level. Power reaching or skilled reaching training:

Recent efforts for stroke rehabilitation have been directed toward functional

and task-specific therapies that focus primarily on ADL and on grossly related precursor activities^{30,31}. A common more element to these recent approaches is substantially increased therapeutic intensity relative to traditional approaches. Increased intensity is defined by a substantially increased volume of therapeutic participation³², an increased amount of direct participation in therapeutic activities, or performance of activities at a higher level of the subject's functional capacity³³. Current controversy thus centers around whether the critical variable for therapeutic efficacy is the task specificity or the intensity of effort involved in therapeutic activities. Thus, while skillbased, task-specific interventions clearly promote important use-dependent cortical reorganization, resistance training apparently can promote additional, beneficial plasticity elsewhere in the neuraxis. In all likelihood, the most effective therapeutic intervention involves a combination of elements.

The Ultimate Goal of Rehabilitation The ultimate goal of rehabilitation promote following stroke is to improvements in function, activities, and participation. Collective efforts are thus required to design effective and efficient rehabilitation interventions. Weakness is not the only impairment in poststroke hemiplegia but weakness plays a significant contributory role to motor disability. By examining the various facets of weakness such as low force production, fatigability, excessive sense of effort, ineffective task-dependent force production etc. we can understand the specific nature of motor impairment and can identify potential strategies to mitigate it's effects, functional improvement and participation in activities.

Future research: Important area for future research is developing a greater understanding of the mechanisms underlying poststroke weakness. Without this information, we are restricted in our efforts to design appropriate rehabilitation interventions to counteract compromised function associated with poststroke weakness. Recent research evidence indicates that therapy³⁴⁻³⁷ "task-specific" produces superior outcomes as compared to traditional therapeutic approaches³⁸⁻⁴¹. However, there is also evidence that increased intensity of therapy leads to more significant functional outcome. There is a need to establish the effectiveness of strength training in task-specific therapies relation to because it may be the case that strength training is an efficient means for delivering high-intensity therapy. To define and implement suitable protocols of strength training into stroke rehabilitation programs, future research should explore the specific factors such as the types of exercise, the frequency, intensity and time spent in strength training, and the number of specific exercises. Moreover, the long-term effects, both longterm training and retention of training, need to be understood. Finally, once gains in strength have been achieved we need to understand how they translate to

functional gains and how they are best maintained.

Precaution: One must recognize that post stroke resistant training may not be suitable for all hemiparetic persons. In this regard, we recommend exercise should be idividualized on clinical judgment appropriate for any rehabilitation setting. High-intensity resistance training is certainly contraindicated in any case before the patient is neurologically stable. Other contraindications significant would involve postsurgical patients and persons with severe osteoporosis, acute orthopaedic or joint injuries. While the patient or client is exercising, his or her blood pressure should be monitored, and precautions should be taken to avoid conditions leading to а valsalva maneuver.

Conclusion

While the number of studies is limited, emerging evidence suggests that persons with poststroke paresis can improve strength through resistance exercise in the absence of negative side effects. including exacerbation of hypertonia. Moreover, these improvements in strength appear to transfer to functional improvements. increases Despite in strength, improvements in functional performance may not occur in hemiplegic persons with low strength and low performance. It is entirely possible that vigorous strength training promotes positive effects on other aspects of physiologic function in this type of at-risk population. In elderly patients, strength training has been demonstrated to decrease

depression and improve sleep patterns, influence bone mass, decrease insulin resistance (Type II diabetes), and normalize blood pressure⁴². Still, many unresolved issues remain. The potential for strength training to improve the overall outcomes of rehabilitation for persons with poststroke hemiplegia warranty further investigations.

References

- Lope-Yunez AM. The management of stroke patients by neurologists: common questions and new observations. Semin Neurol 2002; 22(1): 53-61.
- Zorowitz RD, Gross E, Polinski DM. The stroke survivor. Disabil Rehabil 2002; 24(13): 666-79.
- Katz RT, Rovai GP, Brait C, Rymer WZ. Objective quantification of spastic hypertonia: Correlation with clinical findings. Arch Phys Med Rehabil 1992; 73: 339-47.
- Wagenaar RC, Meijer OG. Effects of stroke rehabilitation (1). J Rehabil Sci 1991; 4(3): 61-73.
- Wagenaar RC, Meijer OG. Effects of stroke rehabilitation (2). J Rehabil Sci 1991; 4(4): 97-109.
- Bohannon RW. Selected determinants of ambulatory capacity in patients with hemiplegia. Clin Rehabil 1989; 3: 47-53.
- Canning CG, Ada L, O'Dwyer NJ. Abnormal muscle activation characteristics associated with loss of dexterity after stroke. J Neurol Sci 2000; 176: 45-56.

- Nadeau S, Arsenault AB, Gravel D. Bourbonnais D. Analysis of the clinical factors determining natural and maximal gait speeds in adults with a stroke. Am J Phys Med Rehabil 1999; 78(2): 123-30.
- Harris ML, Polkey MI, Bath PM, Moxham J. Quadriceps muscle weakness following acute hemiplegic stroke. Clin Rehabil 2001; 15(3): 27481.
- Adams RW, Gandevia SC, Skuse NF. The distribution of muscle weakness in upper motor neuron lesions affecting the lower limb. Brain 1990; 113: 145976.
- Canning CG, Ada L, O'Dwyer NJ. Slowness to develop force contributes to weakness after stroke. Arch Phys Med Rehabil 1999; 80: 66-70.
- 12. Bohannon RW. Walking after stroke: comfortable versus maximum safe speed. Int J Rehabil Res 1992; 15(3): 246-8.
- Ingles JL, Eskes GA, Phillips SJ. Fatigue after stroke. Arch Phys Med Rehabil 1999; 80: 173-8.
- Gandevia SC. The perception of motor commands or effort during muscular paralysis. Brain 1982; 105: 151-9.
- Beer KF, Given JD, Dewald JP. Taskdependent weakness at the elbow in patients with hemiparesis. Arch Phys Med Rehabil 1999; 80(7): 766-72.
- 16. Gowland C, DeBruin H, Basmajian JV, Plews N, Burcea L. Agonist and

antagonist activity during voluntary upper-limb movement in patients with stroke. Phys Ther 1992; 72(9): 62433.

- Davies JM, Mayston MJ, Newham DJ. Electrical and mechanical output of the knee muscles during isometric and isokinetic activity in stroke and healthy adults. Disabil Rehabil 1996; 18(2): 83-90.
- WHO. International classification of functioning, disability and health. Geneva: World Health Organization; 2002.
- Bohannon RW, Andrews AW. Correlation of knee extensor muscle torque and spasticity with gait speed in patients with stroke. Arch Phys Med Rehabil 1990; 71(5): 330-3.
- Nakamura R, Hosokawa T, Tsuji L. Relationship of muscle strength for knee extension to walking capacity in patients with spastic hemiparesis. Tohoku J Exp Med 1985; 145: 335-40.
- 21. Nakamura R, Watanabe S, Handa T, Morohashi L. The relationship between walking speed and muscle strength for knee extension in hemiparetic stroke patients: a follow-up study. Tohoku J Exp Med 1988; 154: 111-3.
- 22. Lindmark B, Hamrin E. Relation between gait speed, knee muscle torque and motor scores in poststroke patients. Scand J Caring Sci 1995; 9: 195-202.

- Pohl PS, Duncan P, Percra S, Long J, Liu W, Zhou J, et al. Rate of isometric knee extension strength development and walking speed after stroke. J Rehabil Res Dev 2002; 39(6): 651-8.
- Nadeau S, Gravel D, Arsenault AB, Bourbonnais D. Plantar flexor weakness as a limiting factor of gait speed in stroke subjects and the compensating role of hip flexors. Clin Biomech (Bristol, Avon) 1999; 14(2):125-35.
- Connelly DM, Vandervoort AA. Improvements in knee extensor strength of institutionalized elderly women after exercise with ankle weights. Physiother Can. 1995; 47(I): 15-23.
- 26. Latham N, Anderson C, Bennett D, Stretton C. Progressive resistance strength training for physical disability in older people. Cochrane Database Syst Rev 2003(2): CD002759.
- 27. Winstein CJ, Rose DK, Tan SM, Lewthwaite R, Chui HC, Azen SP. A randomized controlled comparison of upper extremity rehabilitation strategies in acute stroke: A pilot study of immediate and long-term outcomes. Arch Phys Med Rehabil 2004; 85: 620-8.
- Inaba M, Edberg E, Montgomery J, Gillis MK. Effectiveness of functional training, active exercise, and resistive exercise for patients with hemiplegia.

Phys Ther 1973; 53(1): 28-35.

- 29. Kim CM, Eng JJ, Macintyre DL, Dawson AS. Effects of isokinetic strength training on walking in persons with stroke: a double-blind controlled pilot study. J Stroke Cerbrovasc Dis 2001; 10(6): 265-73.
- Dean CM, Shepherd RB. Taskrelated training improves performance of seated reaching tasks after stroke. Stroke 1997; 28(4): 722-8.
- Malouin F, Potvin M, Prevost J, Richards CL, Wood-Dauphinee S. Use of an intensive task-oriented gait training program in a series of patients with acute cerebrovascular accidents. Phys Ther 1992; 72(11): 781-93.
- 32. Taub E. Constraint-induced movement therapy and massed practice. Stroke 2000; 31(4): 986-8.
- Kwakkel G, Wagenaar RC, Koelman TW, Lankhorst GJ, Koetsier JC. Effects of intensity of rehabilitation after stroke. Stroke 1997; 28:1550-6.
- 34. Kwakkel G, Wagenaar RC, Twisk JWR, Lankhorst GJ, Koetsier JC. Intensity of leg and arm training after primary middle cerebral artery stroke: a randomised trial. The Lancet 1999; 354: 191-6.
- 35. Duncan P, Richards L, Wallace D, Stoker-Yates J, Pohl P, Luchies C, et al. A randomized, controlled pilot study of a home-based exercise program for individuals with mild

and moderate stroke. Stroke 1998; 29: 2055-60.

- Smith GV, Silver KH, Goldberg AP, Macko RP. "Task-oriented" exercise improves hamstring strength and spastic reflexes in chronic stroke patients. Stroke 1999; 30(10): 2112-8.
- Richards CL, Malouin F, WoodDauphinee S, Williams 7I, Bouchard J-P, Brunet D. Taskspecific physical therapy for optimization of gait recovery in acute stroke patients. Arch Phys Med Rehabil 1993; 74: 612-20.
- Dean CM, Richards CL, Malouin F. Task-related circuit training improves performance of locomotor tasks in chronic stroke: a randomized, controlled pilot trial. Arch Phys Med Rehabil 2000; 81(4): 409-17.
- Silver KH, Macko RF, Forrester LW, Goldberg AP, Smith GV. Effects of aerobic treadmill training on gait velocity, cadence, and gait symmetry in chronic hemiparetic stroke: a preliminary report. Neurorehabil Neural Repair 2000; 14(1): 65-71.
- Miltner WH. Bauder H, Sommer M, Dettmers C, Taub E. Effects of constraint-induced movement therapy on patients with chronic motor deficits after stroke: a replication. Stroke 1999; 30(3): 586-92.
- 41. Taub E, Miller NE, Novack TA, Cook EW, Fleming WC,

Nepomuceno CS, et al. Technique to improve chronic motor deficit after stroke. Arch Phys Med Rehabil 1993; 74(4): 347-54.

42. Hurley BF, Roth SM. Strength training in the elderly: effects on risk factors for age-related diseases. Sports Med 2000; 30(4): 249-68.

Treatment of Traumatic Carotid Cavernous Fistula –

Experience of Three Cases in BSMMU

AKHLAQUE HOSSAIN KHAN¹, MOHAMMAD RASHIDUL HASSAN², BAZLUL KARIM³,

KHALED AHMEDUR RAHMAN², KANAK KANTI BARUA⁵

Summary

A variety of surgical techniques have been developed to treat the traumatic carotidcavernous fistulae. The carotid occlusion or the carotid preservation techniques are two basic approaches available. Here we reported three cases of traumatic carotidcavernous fistulae (CCF) two of whom were treated by carotid occlusion technique and other one resolved spontaneously. On admission all patients had pulsatile proptosis, chemosis and bruit over orbit. The diagnosis of CCF was made clinically and on computed tomography or magnetic resonance angiography of brain and confirmed by digital subtraction angiography of carotid arteries. Cross circulation of the carotid artery was checked clinically (Matas Test) and angiographically. Two patients were treated by ligation of internal carotid artery in cervical region and C2 segment of the same intracranially. In one patient which preserve the patency of the carotid artery. But due to less availability of facilities and poor socio-economic status, this procedure is still an appropriate therapeutic option, as reflected by the success at our hospital. However, more affluent patients have options to be treated in other centres for carotid preservation techniques like detachable balloon embolization.

Introduction

Abnormal communications between the cavernous sinus and the carotid artery can be classified by etiology (traumatic; spontaneous; iatrogenic), by flow dynamics (low flow; high flow) and by anatomy (direct versus dural; internal carotid artery versus external carotid artery versus both). A clinically useful classification is the anatomicalangiographic classification by Barrow DL et al in which fistulas are divided in four types. Type A fistulas are direct shunts

between the internal carotid artery (ICA) and the cavernous sinus. Types B-D are dural shunts between meningeal branches of the ICA, ECA or both and the cavernous sinus ¹. Traumatic fistulas are almost always type A fistula and

^{1.} Assistant Professor, Department of Neurosurgery, Bangabandhu Sheikh Mujib Medical University (BSMMU), Shahbag, Dhaka-1000, Bangladesh.

^{2.} Resident, Department of Neurosurgery, BSMMU, Dhaka-1000, Bangladesh.

^{3.} Consultant, United Hospital, Dhaka, Bangladesh.

^{4.} Professor, Department of Neurosurgery, BSMMU, Dhaka-1000, Bangladesh.

fistula was resolved spontaneously. No major complication developed in two patients treated by carotid occlusion. The carotid occlusion technique is old and less popular in view of the great advances of endovascular techniques

rarely resolve without treatment. In type A fistula trauma produces a rent in the intracavernous portion of the internal carotid artery allowing arterial blood to enter the cavernous sinus and its main tributaries, the orbital venous complex, and the inferior petrosal sinus ². A bruit, proptosis and chemosis are most common symptoms. Some would also suffer from headaches, diplopia and visual failure ^{3,4}.

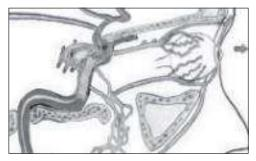

Fig.-1: Schematic representation of a direct CCF.

Treatment of a direct CCF is mandatory for immediate orbital symptom relief and prevent the development to of intracranial venous hypertension. Most direct CCFs can be treated electively, urgent treatment is necessary only in patients with progressive visual loss, corneal exposure, severe proptosis with pain and high intraocular pressure, intolerable bruit, epistaxis, sphenoid sinus aneurysm, severe retro-orbital pain, cortical venous drainage or coma ^{5,6}. When the fistula is small and asymptomatic, further treatment is not indicated. The goal of treatment is the occlusion of the fistula while maintaining carotid artery patency, which is mandatory when the collateral blood flow via the contralateral ICA is insufficient⁷. The treatment of choice for direct CCFs transarterial embolization is with

detachable balloons⁸⁻¹⁰. In some patients this approach is not possible and a transvenous approach via the superior ophthalmic vein or inferior petrosal sinus may be successful¹¹.

An alternative for balloon embolization is detachable platinum coils. Only recently, covered stents suitable for delivery in the cavernous segment of the carotid siphon became available ⁷. Very rarely, if both the transarterial and transvenous approaches fail, pterional craniotomy with a Dolenc approach is a possibility, but this approach is technically difficult ¹².

However, in areas where endovascular facilities are unavailable carotid occlusion techniques are still of value. Carotid occlusion techniques include muscle embolization, ligation of the cervical internal carotid or trapping the fistula between cervical and intracranial occlusions of the internal carotid – either as single or combined procedures ^{13, 14}.

Case Reports Case 1

A 25 year old man was referred for headache. progressive pulsatile exophthalmos and gradual dimness of vision in right eye. He had sustained a road traffic accident 2 years back. Few days after the accident he noticed a small swelling in right supraorbital region. Two months later there was protrusion of right eye ball and both the swelling and supraorbital eyeball became pulsatile. One month later he developed visual dimness in right eye ball and headache. His symptoms continued to increase up to the time of admission to the hospital. Visual acuity examination revealed no PL/PR in right eve and 6/6 in left eve. Chemosis and abducens nerve palsy were present on

right side and intraocular pressure in the right eye was elevated (24 mm Hg). A bruit was audible over the right orbit. Fundoscopy showed primary optic atrophy and dilated vessels in right eye with normal fundus in left side. The diagnosis of a traumatic direct CCF was considered. CT scan of head showed dense lobulated lesion in the right retrobulbar region and right temporal region with contrast enhancement. MR angiography showed an enlarged, hyperintense right cavernous sinus with dilated venous channels, including ipsilateral superior ophthalmic vein (SOV) and inferior petrosal sinus. DSA revealed a rupture of the cavernous segment of the ICA proximal to the ophthalmic artery and early retrograde opacification of the superior ophthalmic vein and inferior petrosal sinus.

contralateral carotid artery. He was treated by ligation of the right internal carotid artery in cervical region and intracranially at C2 segment. Regression of ocular symptoms was obtained after treatment. No immediate postoperative complication was observed.

Case 2

Five months after road traffic accident, a 22 year old male patient presented with right sided pulsatile exophthalmos, chemosis and dilated supraorbital vein. There was no visual disturbance. Intraocular pressure was slightly elevated. Bruit was present over right orbit and temporal fossa.

CT scan of head showed enlarged enhancing right cavernous sinus and superior ophthalmic vein (SOV) and inferior petrosal sinus. Intracerebral perfusion and collateral circulation

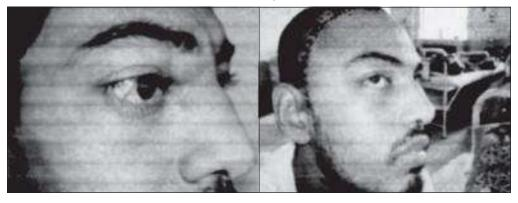

Before operation

After operation

Fig.-2: Patient of CCF showing chemosis, proptosis and supraorbital sweelling. Immediate after operation, proptosis and supraorbital swelling reduced but chemosis still persisted

42

We planned to treat this case by trapping operation of right ICA. Collateral blood flow from opposite ICA was checked clinically by the Matas test and confirmed on DSA. The Matas test was performed with external compression of the showed no anomalies. Digital subtraction angiography (DSA) revealed a right sided, direct, high-flow CCF draining anteriorly into the SOV and posteriorly into the basilar plexus and inferior petrosal sinus.

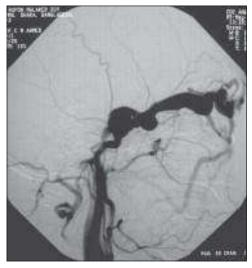

Fig.-3: DSA shows a direct fistula between the intracavernous segment of the right ICA He was treated by the same procedure as that of the first case. Post-operatively proptosis and pulsation were reduced but radiological evaluation could not be done.

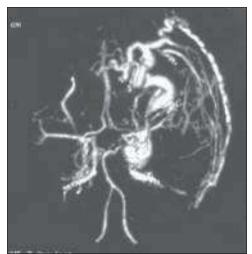

eyelid. CT scan of head, MR angiography and DSA revealed left carotid cavernous fistula draining into in left SOV and left inferior petrosal sinus.

and the cavernous sinus with dilated superior ophthalmic vein and inferior petrosal sinus.

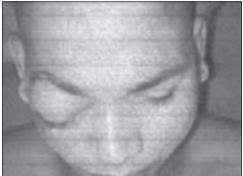

Fig.-4: Proptosis due to CCF

Case 3

A 12 year old girl was referred for headache, pulsatile exophthalmos and chemosis in left eye following blunt head trauma. She had no visual disturbance. Bruit was present over left orbit and dilated veins were visible in left upper **Fig.-5:** DSA shows a direct fistula between the intracavernous segment of the left ICA and the cavernous sinus with dilated superior ophthalmic vein and inferior petrosal sinus.

She was treated conservatively and over one month period exophthalmos and chemosis regressed spontaneously. However radiologically CCF persisted.

Discussion

We have treated two cases of traumatic by ligating the internal carotid CCF artery both in the neck and in the supraclinoid portion thus isolating the fistula between an intracranial carotid ligation and a cervical carotid ligation the so called 'trapping' operation. It is one of the carotid occlusion techniques used for the treatment of traumatic CCF. This carotid occlusion procedure is now less common and susceptible to impairment of the cerebral circulation on the side of the occluded carotid artery. However, considering limited availability of endovascular facility and the patient's low socio-economic status we still can give benefit using this procedure. In Udon Thani Center Hospital, Thailand 12 patients during the period from 1997 to 2002 were treated by carotid occlusion technique and success rate was 91.6% 14.

Spontaneous remission may occur in 5-10% of patients¹⁵. In our experience, clinical features resolved spontaneously in one patient. None of the patients has recurrence till now but long term follow up is necessary.

Conclusion

In BSMMU we have treated two cases of traumatic CCF by carotid occlusion technique with no major complication. Though endovascular technique is now the standard treatment for this type of CCF, carotid occlusion technique is still an alternative method in centres with technical and financial limitations.

References

1. Barrow DL, Spector RH, Braun IF,

Tindall SC, Tindall GT. Classification and treatment of spontaneous carotidcavernous sinus fistulas. *J Neurosurg* 1985; 62: 248–56.

- Brosnahan D, McFadzean R M and Teasdale E. Neuro-ophthalmic features of carotid cavernous fistulas and their treatment by endoarterial balloon embolisation. J Neurol Neurosurg Psychiatry 1992; 55: 553-6.
- 3. Jorgensen JS, Gutthoff RF. 24 cases of carotid cavernous fistulas:
- 44

frequency, symptoms, diagnosis and treatment. *Acta Ophthalmol* 1985; 63(Suppl 173): 67–71.

- Martin Jr JD, Mabon RF. Pulsating exophthalmos: review of all reported cases. *JAMA* 1943; 121: 330–4.
- Albuquerque F, Heinz G, Mac-Dougall C. Reversal of Blindness after Transvenous Embolization of a Carotid-Cavernous Fistula: Case Report. *Neurosurgery* 2003; 52: 233-70
- Fabian T, Woody J, Ciraulo D, Lett E, Phlegar R, Barker D, et al. Posttraumatic Carotid Cavernous Fistula: Frequency, Analysis of Signs, Symptoms, and Disability Outcomes after Angiographic Embolization. *J Trauma* 1999; 47: 275-81
- Naesens R, Mestdagh C, Breemersch M, Defreyne L. Direct

carotid-cavernous Fistula: a case report and Review of the literature.

Bull Soc belge Ophtalmol 2006; 299: 4354.

- Barnwell S, O'neill O. Endovascular therapy of carotid cavernous fistulas. *Neurosurgery Clinics of North America* 1994; 5: 485-95.
- Lewis A, Tomsick T, Tew J. Management of 100 Consecutive Direct Carotid- cavernous Fistulas: Results of Treatment with Detachable Balloons. *Neurosurgery* 1995; 36: 23944.
- Mostafa G, Sing R, Matthews B, Heniford B. Traumatic Carotid Cavernous Fistula. J Am Coll Surgeons 2002; 194: 841.
- 11. Hanneken AM, Miller NR, Debrun GM. Treatment of carotid cavernous sinus fistulas using a detachable balloon catheter through the superior ophthalmic vein. *Arch Ophthalmol* 1989; 107: 87-92.
- Yong-Kwang T, Hon-Man L, Shu-Ching H. Direct surgery of Carotid Cavernous Fistulae and Dural Arteriovenous Malformations of the Cavernous Sinus.

Neurosurgery 1997; 41: 798-806.

- Pagni CA, Perria C, Giovanelli M. Carotid – cavernous fistula and its surgical management. *Acta Neurochirurgica* 1968; 18: 268-77.
- 14. Thanapura C. Treatment of traumatic carotid-cavernous fistula at the Udon Thani Center Hospital. *Journal of Clinical Neuroscience* 2004; 11: 498500.
- 15. Hamby WB. Carotid–cavernous fistula: report of 32 surgically treated cases and suggestions for definitive operation.

J Neurosurg 1964; 21: 859-66.

Malignant Thymoma in a Patient with Myasthenia Gravis - A Case Report

ABDUL KADER SHAIKH¹, BAHADUR ALI MIAH¹, SYEDA TABASSUM ALAM², AKM ANWAR ULLAH⁵, ANISUL HAQUE⁵, REZAUL KARIM KHAN⁵, HASAN ZAHIDUR RAHMAN⁴, MD SHAHIDUL ALAM², RAFIQUL ISLAM⁴, MOHAMMAD KHALED HASAN³, M AFTAB UDDIN⁶

Summary :

Invasive thymomas thvmic and carcinomas are relatively rare tumours, which together represent about 0.2% to 1.5% of all malignancies. We are reporting a 48 years old patient who was businessman, а nondiabetic, nonhypertensive, admitted in neurology department of Bangabandhu Sheikh Mujib Medical University (BSMMU), Dhaka, Bangladesh with the complaints of dropping of both upper eye-lids, difficulties in swallowing, mastication, & movement of eyeballs, and blurring of vision. The patient was operated on with the diagnosis of myasthenia gravis to the thymus. Histological remove examination of the tumour specimen revealed lymphocyte rich thymoma which showed thick fibrous band and focal calcification.

Introduction

Thymomas are epithelial tumours of the thymus, which may or may not be extensively infiltrated by non-neoplastic lymphocytes. The term, thymoma, is customarily used to describe neoplasms that show no overt atypia of the epithelial component. A thymic epithelial tumour that exhibits clear-cut cytologic atypia and histologic features no longer specific to the thymus is known as a thymic carcinoma (also known as type C thymoma)¹. Invasive thymomas and thymic carcinomas are relatively rare tumours, which together represent about 0.2-1.5% of all malignancies². Thymic carcinomas are rare and have been reported to account for only 0.06% of all thymic neoplasms³. In general, thymomas are indolent tumours with a tendency toward local recurrence rather than metastasis. Thymic carcinomas, however, are typically invasive, with a high risk of relapse and death^{4, 5}.

Most patients with thymoma or thymic carcinoma are aged 40 through 60 years⁶. The etiology of these types of tumours are not known. In about 50% of the patients, thymomas/thymic carcinomas are detected by chance with plain-film chest radiography⁶. Ninety percent occur in the anterior mediastinum⁷.

Approximately 30% of the patients with thymoma/thymic carcinoma are asymptomatic at the time of diagnosis⁶. In other cases, the presenting clinical signs

(excluding thymic carcinoma) were found to be associated with myasthenia gravis¹⁷. Although the oncologic prognosis of thymoma is reported to be more favourable in patients with

4. Associate Professor of Neurology, BSMMU, Dhaka.

6. Professor of Cardio-thoracic Surgery, BSMMU, Dhaka.

of these types of tumours may include coughing, chest pain, and signs of upper congestion. airway Paraneoplastic autoimmune syndromes associated with thymoma include myasthenia gravis, polymyositis, lupus erythematosus, rheumatoid arthritis, thyroiditis, and Sjögreen syndrome, among others^{6,8,9}. Autoimmune pure red cell aplasia and hypogammaglobulinemia affect approximately 5% 5-10%. and respectively, of patients with thymoma7. Thymoma-associated autoimmune disease involves an alteration in circulating T-cell subsets^{10, 11}. The primary T-cell abnormality appears to be related to the acquisition of the CD45RA+ phenotype on naive CD4+ T cells during terminal intratumourous thymopoiesis, followed by export of these activated CD4+ T cells into the circulation¹². In addition to T-cell defects. B-cell lymphopenia has been observed in thymoma-related immunodeficiency, with hypogamma-globulinemia (Good syndrome) and opportunistic infection¹³⁻ ¹⁵. In contrast to thymoma, the association of thymic carcinoma and autoimmune diseases is rare^{8, 16}.

In a large retrospective study, approximately 47% of thymoma cases

myasthenia gravis than in patients without myasthenia gravis⁷, treatment with thymectomy may not significantly improve the course of thymomaassociated myasthenia gravis^{18, 19}.

Thymoma and thymic carcinoma should be differentiated from a number of nonepithelial thymic neoplasms, including neuroendocrine tumours, germ cell tumours, lymphomas, stromal tumours, tumour-like lesions (such as true thymic hyperplasia), thymic cysts, metastatic tumours, and lung cancer^{1, 20}. Standard primary treatment for these types of tumours is surgical with enbloc resection for invasive tumours, if possible^{4, 6, 7, 21}. Depending on tumour stage, multimodality treatment includes the use of radiation therapy and chemotherapy with or without surgery₆, 22.

Thymoma has been associated with an increased risk for second malignancies, which appears to be unrelated to thymectomy, radiation therapy, or a clinical history of myasthenia gravis^{19, 23, 24}.

Computed tomography (CT) may be useful in the diagnosis and clinical

^{1.} Assistant Professor of Neurology, Bangabandhu Sheikh Mujib Medical University (BSMMU), Dhaka.

^{2.} MD (Neurology) Student, BSMMU, Dhaka.

^{3.} Medical Officer, Department of Neurology, BSMMU, Dhaka.

^{5.} Professor of Neurology, BSMMU, Dhaka.

staging of thymoma, especially for noninvasive tumours. CT scan is usually accurate in predicting tumour size, location, and invasion into vessels, the pericardium, and the lung. CT scan cannot predict, however, invasion or resectability with accuracy^{25, 26}.

Case Presentation

A 48 years old patient who was a businessman, non-diabetic. nonhypertensive, got himself admitted in neurology department of Bangabandhu Sheikh Mujib Medical University, Dhaka, Bangladesh with the complaints of dropping of both upper eyelids with difficulty in swallowing, mastication, movement of eyeballs and blurring of vision for 6 months. The patient also reported some sorts of general weakness. The complaints that expressed were very mild in early morning, but became more more worse with the advancement of the day. The patient also reported about dyspnoea seven days back, and double vision for last 3 months.

After getting admission in the hospital, thorough clinical examinations and

laboratory tests were done according to symptoms and history as mentioned below. On neurological examination we found bilateral ptosis, diplopla, normally reacting pupils and normal cognitive function.

In the examination of motor system, muscle tone and power were reduced where as bulk was normal. All reflexes and cerebellar function were normal.

Initial laboratory data showed a haematocrit value of 44.00%, the white cell count was 12,000/mm³ with 84% neutrophils, 13% lymhocytes, 2% Monocytes, and 1% eosinophil. Blood chemistry findings were all within normal limits. Serum FT₄ and TSH levels were normal.

Antiacetylcholine receptor antibody (Anti achRab) level was not done.

In the CT scan of brain there was mild atrophic changes in the brain with secondary effects in the ventricles & other fluid containing spaces.

CT scan of the chest - showed an enlarged thymic mass in the supervisor mediastinum.

The patient was operated on with the diagnosis of myasthenia gravis to remove the thymus. A standard median transsternal thoracotomy was performed. Thymus was found highly adhesive with pericardium and pleura. Partial excision of the thymus was done and sent for histopathological examination.

Histological examination of the specimen revealed lymphocyte rich thymoma

which showed thick fibrous band and focal calcification.

In addition to partial resection of the tumour, the patient was treated with anticholinesterase, local radiotherapy, and chemotherapy. Now the patient is on anticholinesterase medication only.

Investigations done on 15.5.2009 showed Hb-15.2 gm/dl, Tc- 7300/cm³, P-68%, L29%, E-2%, M-1%, ESR - 27 in first hour. At present patient is getting tab. Pyridostigmine Tab. (60 mg) 6 hourly.

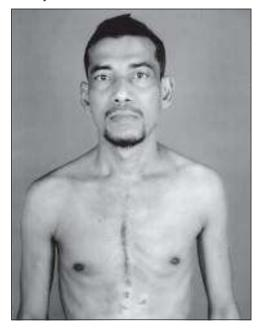

Fig.-1: Showing standard median transsternal thoracotomy scar in a patient of myastheina gravis with malignant thymoma.

Discussion

Approximately half of all thymomas never produce symptoms, and are discovered

incidentally, either on a routine chest X-ray or at autopsy²⁷.

The symptoms of myeasthenia gravis (MG) usually precede the discovery of a thymoma. Reports indicate the association of MG with thymoma to be about 15% but increase to 35% in older patients²⁸. Ocular symptoms like diplopia and ptosis are the commonest clinical presentations in MG seen in more than 50% of patients²⁹.

Thymus develops from the ventral portion of the third and fourth pharyngeal pouches and then descends into the anterior mediastinum by the sixth week of gestation. Thymic ectopia results from failure of this migration. Aberrent nodules thymic tissue are found of in approximately 20% of humans. Although the majority of aberrent nodules are located laterally in the neck, ectopic thymic nodules also have been reported in the base of the skull, in the mediastinum and at the root of the bronchus³⁰.

As we suspected this as a case of thymic growth, we undertook various imaging procedures, among which, CT scan was more informative. Keen and Libshitz reported that the presence or absence of intervening fat planes on CT accurately predicts vascular and/or pericardial invasion³¹. However Fon GT et al. reported that although the presence of preserved fat planes between a thymoma and the adjacent vascular structures reliably excludes macroscopic invasion, the absence of such fat does not consistently indicate an invasive tumour³². Chiou GT et al³³. defined three categories of mediastinal fat planes; complete preservation, partial obliteration or preservation, and complete obliteration^{34, 35}.

The patient was operated with the diagnosis of myasthenia gravis due to thymic growth (hyperplasia or tumour) to remove the thymus. Thymus was found highly adhesive with pericardium and pleura.

Pericardial involvement by thymic tumours is usually a late stage observation in primary mediastinal thymomas. The development of massive pericardial effusion associated with pericardial metastasis of thymoma is described by various authours. In some cases it was the first clinical sign of an tumour³⁶⁻³⁹. orthotopic thymic Thymomas originating primarily in the pericardium. however. are rarelv reported neoplasms. A review of literature reveals a total of nine cases of primary intrapericardial thymoma: four in the AFIP series⁴⁰, two reports addressing diagnostic procedures and follow-up issues^{41,42}, and three incidental autopsy cases^{43, 44}. Patients were mostly elderly women and presented clinically with symptoms of right heart congestion. The histopathology of the thymic tissue after operation showed malignancy.

The two basic elements of the thymus gland are the epithelial cells and the lymphocytes. The large majority of the tumours designated as thymomas are composed of a mixture of these two elements, the relative proportions varying considerably from case to case and even in different areas of the same tumour. The designition of thymoma is restricted to neoplasms of the thymic epithelial cells, regardless of the presence or absence of a lymphoid component. lt thus follows that cells identification of epithelial constitutes a sine qua non for the histopathologic diagnosis of thymoma. Occasionally, however, differential diagnosis from other tumours, particularly malignant lymphoma and germinoma (seminoma), may he impossible under these circumstances. In some instances, the newly developed immunologic technics may provide a definitive answer. Kodama T et al44. reported that most thymomas are focally or diffusely stained with monoclonal antibody.

Leu-7, and all thymomas are stained for keratin in varying degrees. This makes a good marker for differential diagnosis between thymoma and lymphoma or seminoma45, 46.

The prognosis of patients with thymoma is related to the stage of the tumour. Several other factors also influence prognosis, including degree of surgical resection and the presence of parathymic syndromes.

Although the presence of myasthenia gravis in patients with thymoma had been regarded as an indicator of poor prognosis, recent evidence suggests that this is not the case. There are reports of improved survival rates for patients with myasthenia gravis with thymoma^{47,48}. Indeed, prognosis may be improved because the thymomas are diagnosed at an earlier stage. In

addition, the recurrence rate of patients with myasthenic thymoma is lower than that of patients with nonmyasthenic thymoma⁴⁹.

References

- Rosai J. Histological Typing of Tumours of the Thymus. New York, NY: SpringerVerlag, 2nd ed. 1999; p. 31.
- 2. Fornasiero A, Daniele O, Ghiotto C. Chemotherapy of invasive thymoma. J Clin Oncol 1990; 8 (8): 1419-23.
- Greene MA, Malias MA. Aggressive multimodality treatment of invasive thymic carcinoma. J Thorac Cardiovasc Surg 2003; 125 (2): 434-6.
- Ogawa K, Toita T, Uno T. Treatment and prognosis of thymic carcinoma: a retrospective analysis of 40 cases. Cancer 2002; 94 (12): 3115-9.
- Blumberg D, Burt ME, Bains MS. Thymic carcinoma: current staging does not predict prognosis. J Thorac Cardiovasc Surg 1998; 115 (2): 303-8.
- Schmidt-Wolf IG, Rockstroh JK, Schüller HI. Malignant thymoma: current status of classification and multimodality treatment. Ann Hematol 2003; 82 (2): 69-76.
- Cameron RB, Loehrer PJ Sr, Thomas CR Jr. Neoplasms of the mediastinum. In: DeVita VT Jr, Hellman S, Rosenberg SA, eds. Cancer:

Principles and Practice of Oncology. 7th ed. Philadelphia, Pa: Lippincott Williams & Wilkins, 2005; pp 845-58.

- Levy Y, Afek A, Sherer Y. Malignant thymoma associated with autoimmune diseases: a retrospective study and review of the literature. Semin Arthritis Rheum 1998; 28 (2): 73-9.
- 9. Thomas CR, Wright CD, Loehrer PJ. Thymoma: state of the art. J Clin Oncol 1999; 17 (7): 2280-9.
- Hoffacker V, Schultz A, Tiesinga JJ. Thymomas alter the T-cell subset composition in the blood: a potential mechanism for thymomaassociated autoimmune disease. Blood 2000; 96 (12): 3872-9.
- Buckley C, Douek D, Newsom-Davis J. Mature, long-lived CD4+ and CD8+ T cells are generated by the thymoma in myasthenia gravis. Ann Neurol 2001; 50 (1): 64-72.
- Ströbel P, Helmreich M, Menioudakis G. Paraneoplastic myasthenia gravis correlates with generation of mature naive CD4(+) T cells in thymomas. Blood 2002; 100 (1): 159-66.
- Tarr PE, Sneller MC, Mechanic LJ. Infections in patients with immunodeficiency with thymoma (Good syndrome). Report of 5 cases and review of the literature. Medicine (Baltimore) 2001; 80 (2): 123-33.
- 14. Montella L, Masci AM, Merkabaoui G.

B-cell lymphopenia and hypogammaglobulinemia in thymoma patients. Ann Hematol 2003; 82 (6): 343-7.

- 15. Cucchiara BL. Forman MS. McGarvev MI. Fatal subacute cytomegalovirus encephalitis associated with hypogammaglobulinemia and thymoma. Mayo Clin Proc 2003; 78 (2): 223-7.
- 16. Ritter JH, Wick MR. Primary carcinomas of the thymus gland. Semin Diagn Pathol 1999; 16 (1): 1831.
- 17. Okumura M, Ohta M, Tateyama H. The World Health Organization histologic classification system reflects the oncologic behavior of thymoma: a clinical study of 273 patients. Cancer 2002; 94 (3): 62432.
- Budde JM, Morris CD, Gal AA.
 Predictors of outcome in thymectomy for myasthenia gravis. Ann Thorac Surg 2001; 72 (1): 197-202.
- 19. Evoli A, Minisci C, Di Schino C. Thymoma in patients with MG: characteristics and long-term outcome. Neurology 2002; 59 (12): 1844-50.
- 20. Strollo DC, Rosado-de-Christenson ML. Tumours of the thymus. J Thorac Imaging1999; 14 (3): 152-71.
- 21. Moore KH, McKenzie PR, Kennedy CW. Thymoma: trends over time.

Ann Thorac Surg 2001; 72 (1): 203-7.

- Ogawa K, Uno T, Toita T. Postoperative radiotherapy for patients with completely resected thymoma: a multi-institutional, retrospective review of 103 patients. Cancer 2002; 94 (5): 1405-13,
- 23. Pan CC, Chen PC, Wang LS. Thymoma is associated with an increased risk of second malignancy. Cancer 2001; 92 (9): 2406-11.
- Engels EA, Pfeiffer RM. Malignant thymoma in the United States: demographic patterns in incidence and associations with subsequent malignancies. Int J Cancer 2003; (4): 546-51.
- Sperling B, Marschall J, Kennedy R. Thymoma: a review of the clinical and pathological findings in 65 cases. Can J Surg 2003; 46 (1): 37-42.
- Rendina EA, Venuta F, Ceroni L. Computed tomographic staging of anterior mediastinal neoplasms. Thorax 1988; 43 (6): 441-5.
- Sachiko F, Tomio Y, Rieko M, Kohji M, Keisuke I, Shigeki N. Intracaval and Intracardiac Extension of Malignant Thymoma. Internal Medicine1993; 32(3): 257-60.
- Rosenow EC III, Hurley BT. Disorders of the thymus: a review. Arch Intern Med 1984; 144:763-70.

- 29. Drachman DB. Myasthenia gravis. *N Engl J Med* 1994; 330:1797-810.
- Keen SJ, Libshitz HI. Thymic lesions: experience with computed tomography in 24 patients. Cancer 1987; 59: 1520.
- Fon GT, Bein ME, Mancuso AA, Keesey JC, Lupetin AR,Wong WS. Computed tomography of the anterior mediastinum in myasthesia gravis: A radiographic-pathologic correlative study. Radiology 1982; 142: 135.
- Chiou GT, Chen CL, Wei J, Hwang WS. Reconstruction of superior vena cava in invasive thymoma. Chest1990; 97: 502.
- Bechtold RE, Wolfman NT, Karstaedt N, Choplin RH. Superior vena caval obstruction: detecting using CT. Radiology1985; 157:485.
- Rosai J, Levine GD. *Tumours of the Thymus*. Washington DC. Armed Forces Institute of Pathology; 1975; 1:151-3.
- Chow W-H, Chow T-C, Chiu S-W: Pericardial metastasis and effusion as the initial manifestation of malignant thymoma: identification by crosssectional echocardiography. Int J Cardiol 1992; 37:258-60.
- 36. Loire R, Hellal H. Péricardites néoplastique. Etude par thoracotomie

et biopsie daps 80 cas. Presse Méd 1993; 22: 244-8.

- Nishimura T, Kondo M, Miyazaki S. Two dimensional echocardiographic findings in cardiovascular involvement by invasive thymoma. Chest 1982; 81:752-4.
- Venegas RJ, Sun NC. Cardiac tamponade as a presentation of malignant thymoma. Acta Cytol 1988; 32:257-62.
- McAllister HA, Fenoglio JJ. Atlas of Tumour Pathology. Tumours of the cardiovascular system. Second series, fascicle 15. Washington DC: Armed Forces Institute of Pathology, 1978; 330-2.
- 40. Eglen DE. Pericardial based thymoma: diagnosis by fine needle aspiration. Indiana Med 1986; 79: 5268.
- Iliceto S, Quagliara D, Calabrese P. Visualization of pericardial thymoma and evaluation of chemotherapy by two dimensional echocardiography. Am Heart J 1984; 107: 605-6.
- Burke A, Virmani R. Tumours of the heart and the great vessels. Third series, fascicle 16. Washington DC Armed Forces Institute of Pathology, 1996; 295-7.
- Mirra M, Zanella M, Bussani R. Intrapericardial thymoma. Arch Pathol Lab Med 1997; 121: 59-63.
- Kodama T, Watanabe S, Sato YI. An immunohistochemical study of thymic epithelial tumours. I. Epithelial component. Am J Surg Pathol 1986; 10:26, 129-35.

- Sato Y, Watanabe S, Mukai K. An immunohistochemical study of thymic epithelial tumours. 2. Lymphoid component. Am J Surg Pathol 1986; 10: 862.
- Pescarmona E, Rendina E, Venuta F, Arcangelo E, Pagani M, Ricci C, et al. Analysis of prognostic factors and clinicopathological staging of thymoma. Ann Thorac Surg 1990; 50:534-8.
- 47. Verley JM, Hollmann KH. Thymoma: a comparative study of clinical stages, histologic features, and survival in 200 cases. Cancer 1985; 55:1074-86.
- Monden Y, Nakahara K, Lioka S, Nanjo S, Ohno K, Fujii Y, et al.
 Recurrence of thymoma: clinicopathological features, therapy, and prognosis. Ann Thorac Surg 1985; 39:165-9.

Relation between Hydrocephalus with Vertical Dimension of The Suprasellar Nonpituitary Space Occupying Lesions

MD ATIKUR RAHMAN¹, KANAK KANTI BARUA², M AFZAL HOSSAIN², ABUL KHAIR², MOZAMMEL HOQUE³

Abstract:

To evaluate the association of the vertical dimension of the suprasellar nonpituitary space occupying lesions (LOC) with occurrence of hydrocephalus and to find out vertical dimension of the suprasellar nonpituitary space occupying lesions as well as to find out the existence and extent of the hydrocephalus.

Background: Patients of suprasellar space occupying lesions presented with headache, visual disturbances and hormonal imbalance and consulted with medicine, eye specialist and sometimes endocrinologist. In many situations it seems that by the time Computed tomography (CT) scan and Magnetic resonance imaging (MRI) diagnosis has made, the patient has already became blind. Sometimes the patient present with features of raised intracrainal pressure (ICP) due to obstructive hydrocephalus. A patient with acute hydrocephalus has rapid deterioration of his/her vision. Few studies have been done on the effect of suprasellar space occupying lesions on the cerebrospinal fluid(CSF) pathways in some center but in our country this type of study has not been done before.

When the tumours grow upward and elevates the floor of the third ventricle,

the pathways of CSF flow is obstructed between lateral, third and fourth ventricle. But if tumours are small in size then hydrocephalus (HCP) does not occur. So we felt upward growth of the non pituitary suprasellar space occupying lesions is an important factor for development of HCP. This can lead to severe morbidity and poor outcome of treatment and may be the predictor of treatment results. Therefore we undertook the study.

Methods: The study was a cross sectional study. The study was done on patients with CT scan or MR imaging diagnosis of suprasellar lesions, whose histopathological study revealed that the SOL was non-pituitary in nature.

Results: A total of 35 patients with suprasellar non-pituitary space occupying lesions were studied. Majority (74.29%) them of were craniopharyngiomas. Other were menigiomas 17.14%. Gliomas 5.71% and Rathke's cleft cyst 2.86%. 71.53% of the patients had vertical dimension more than 4 cm and 28.57% had below 4 cm. Hydrocephalus were present in 25 cases and absent in 10 cases.

Introduction:

Tumours of the suprasellar region such as adenomas of the pituitary gland,

hormone secreting pituitary tumours. Most of them are microprolactinoma

(<1cm in diameter) and few are macroprolactinoma (>1cm in diameter). The term giant prolactinoma is used for tumours larger than 4 cm in diameter. Clinical manifestations are attributed to marked hyperprolactinemia, gonadal failure, and neurological symptoms. The development of symptomatic hydrocephalus due a pituitary to adenoma is an exceptional event. Only a limited number of cases have been reported so far⁴. Suprasellar meningiomas originate from the arachnoid layer connected to the dura of the anterior or posterior clinoidal process, or the tuberculum, dorsum or diaphragma sellae. Tumours originating from the pituitary stalk are rare. Such lesions may include germinomas. astrocytomas, histiocytosis Х. hamartomas, and sarcoidosis. Meningiomas frequently occur in the

suprasellar region and require a different therapeutic strategy¹. Suprasellar meningiomas arise in close proximity to the optic chiasma, displacing it posteriorly and superiorly and stretching it. So visual symptoms are early and common⁵.

Rathke's cleft cysts (RCCs) are benign, epithelium-lined intrasellar cysts believed to originate from remnants of the Rathke's pouch. RCCs are commonly round, ovoid, or dumbbell

^{1.} Resident, Department of Neurosurgery, Bangabandhu Sheikh Mujib Medical University (BSMMU), Dhaka.

^{2.} Professor, Department of Neurosurgery, BSMMU, Dhaka.

^{3.} Professor, Department of Bio-chemistry, BSMMU, Dhaka. craniopharyngiomas, non-neoplastic cystic lesions (especially Rathke's cleft cysts) and meningiomas are frequently encountered in neurosurgical practice¹. Patients with lesions in the suprasellar regions may present with hydrocephalus. In larger suprasellar tumours, effacement and compression of the 3rd ventricle may be seen. Distortion of interventricular foramina may result in unilateral or bilateral ventricular dilatations. This is more common in craniopharyngiomas than in pituitary adenomas². Most of the craniopharyngiomas occupy the suprasellar space and often extend into parasellar, intrasellar or retrosellar space. Symptoms reflect the tumour's close proximity to the optic apparatus, hypothalamic pituitary axis and ventricular systems. Upward growth into the region of the hypothalamus gives these tumours the potential to affect overall endocrine control. If these lesions impinge on the pituitary stalk, they can effectively disconnect the hypothalamus from the neurohypophysis. Symptoms of increased intracranial pressure may also result if these growths disturb the ventricular system and results in hydrocephalus³. Pituitary tumours are common lesions believed to account for 10-15% of all intracranial tumours. Prolactinoma is the most common of the

shape. Because of their cystic nature, most of the RCCs expand into the suprasellar cistern through the cleft of the diaphragma sella. Patients with symptomatic RCC, the cyst was found in intrasellar and suprasellar locations⁶. Other tumours of the suprasellar region include chiasmatic gliomas, germinomas, haemangiomas, epidermoids, dermoids, lymphomas and metastatic ones⁷.

Materials and Methods:

The study was done in the department of neurosurgery, Bangabandhu Sheikh Mujib Medical University, Dhaka, Bangladesh on patients with CT scan or MRI imaging diagnosis of suprasellar lesions, whose histopathological study revealed the SOL was non-pituitary in nature. The duration of study was from October 2007 to April 2009. Fourteen patients were recorded from OPD where they came for follow up and rest 21 patients were studied during their hospital stay. All the patients were evaluated on the basis of history, clinical examination, neuroimage (CT and MRI) findings and histopathological reports.

Results:

A total of 35 patients with suprasellar nonpituitary space occupying lesions were studied. Majority (74.29%) of them were craniopharyngiomas. Others were menigiomas 17.14%. Gliomas 5.71% and Rathke's cleft cysts 2.86%. 71.53% of the patients had vertical dimension more than

4cm and 28.57% had below 4cm. Hydrocephalus was present in 25 cases and absent in 10 cases.

Table-I
Distribution of the patients by age (n-35)

Age	groups	in	years	Frequency
Feice	entage			
0-10			10	28.57%
11-20			8	22.86%
21-30			10	28.57%
31-40			6	17.14%
41-50			0	0%
51-60			0	0%
61-70			1	2.86%
Total			35	100%

Table-I shows age distribution of craniopharyngiomas. Majority (28.57%) of them were in the group of 0-10 years followed by age groups 11-20 years and 21-30 years, 31-40 years (17.14%) and 6170 years (2.86%). The mean age was 18.87 years. The minimum age of the cases was

5 years and maximum age was 65 years.

Table -II				
Distribution of the patients by sex (n-35)				
Sex Frequency Percentage				
Male	24	68.57%		
Female	11	31.43%		
Total	35	100%		

Table-II shows the distribution of patients by sex. 68.57% of the patients were male and 31.43% of them were female. Male to female ratio was 2.18:1.

Table-III

Distribution of suprasellar non-pituitary space occupying lesions by types (n-35)

Types	Frequ	iency Pe	rcentage
Craniopharyngion	na 2	26	74.29%
Suprasellar menir	ngioma	a 06	17.14%
Suprasellar gliom	a i	02	5.71%
Rathke's cleft cys	t	01	2.86%
Total		35	100%
Table-III show	/S	distributi	on of
suprasellar r	non-pit	uitary	space
occupying lesion	ns by	types.	Majority
(74.29%) of	F	them	were
craniopharyngiom	nas.	Others	were
menigiomas 17.	14%,	Gliomas	5.71%

symptoms were present in 34.29% of cases.

Table-V

Vertical dimension of suprasellar nonpituitary space occupying lesions (n-35)

Vertical Percentage	dimension	Frequency
>4cm	25	71.53%
<u><</u> 4cm	10	28.47%
Total	35	100%

Table-V shows the vertical dimension of the suprasellar non-pituitary space occupying lesions. 71.53% of the patients had vertical dimension more than 4 cm and 28.47% had less than 4 cm.

Table-VI

Distribution of patients with hydrocephalus in suprasellar nonpituitary space occupying lesions (n-32)

SOL	HCP Presen	t Percentage
Crainopharyngi	oma 21	60%
Meningioma	2	5.71%
Glioma	2	5.71%
Rathke's cleft c	yst 0	0%
Total	25	71.42%

Table-VI shows HCP present in thesuprasellarnon-pituitaryoccupyinglesions.60%wereincraniopharyngiomas,5.71%were

Table-IVDistribution of patients by presenting
symptoms (n-35)

and Rathke's cleft cyst 2.86%.

Symptoms	Frequency	Percentage
Headache	33	94.29%
Visual Disturbance	26	74.28%
Vomiting	25	71.43%
Endocrine abnormalities 22		62.86%

Table-IV shows the presenting symptoms among the patients with suprasellar nonpituitary space occupying lesions. More than 90% presented with the complaints of headache, 74.28% of the patient had disturbances, visual 62.86% had endocrine abnormalities and 71.43% had occasional vomiting. Other minor

menigiomas and gliomas respectively. No HCP was seen in Rarhke's cleft cyst in this series. Over all 71.42% of the patients had HCP.

Table-VII

Distribution of patients without hydrocephalus in suprasellar nonpituitary space occupying lesions.

SOL	HCP absent	Percentage
Cranopha-ryngio	oma 5	14.29%
Meningioma	4	11.43%
Glioma	0	
Rathke' cleft cys	st 1	2.86%
Total	10	
		28.58%

Table-VII shows HCP absent in the suprasellar non-pituitary space occupying lesions. HCP was absent in 14.29% cases of craniopharyngiomas, in 11.43% cases of menigiomas and in 2.86% cases of Rarhke's cleft cyst. Total 28.58% of the patients had no HCP.

Table-VIII shows the association between vertical dimensions of the suprasellar nonpituitary space occupying lesions with hydrocephalus. Pearson (χ^2) test value was 6.776 with degree of freedom¹. p value was found <0.01, which was significant to establish the association between upward growth of suprasellar non-pituitary space occupying lesions with hydrocephalus.

Table-VIII

Association between vertical dimensions of suprasellar non-pituitary space occupying lesions with hydrocephalus (n-35)

	Hydroc	ephalus	Total
Vertical Dimension			
of suprasrellar SOL	Present	Absent	
>4cm	21	4	25
<u><</u> 4cm	4	6	10
Total	25	10	35

Pearson Chi-Square (χ^2) test value 6.776 df=

1

P value <0.01 (p value <0.05 was considered significant in 95% confidence limit)

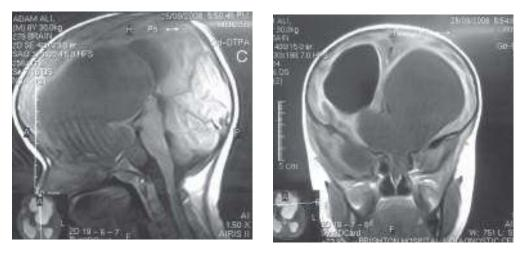

MRI of brain with contrast sagittal view MRI of brain with contrast, coronal section shows upward growth of cranio- shows upward growth of pharyngioma. craniopharyngioma. This occupied the third

and part of left lateral ventricle, Right lateral ventricle is also shown dilated.

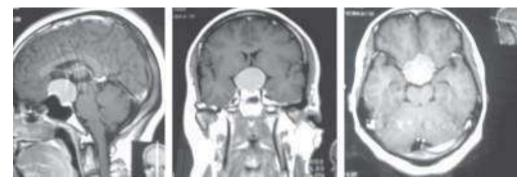

MRI of Brain with contrast shows suprasellar meningioma in sagittal, coronal and axial views without ventricular dialtaion.

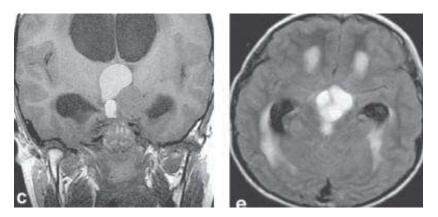

MRI of brain, coronal (contrast) and axial (FLAIR) films shows craniopharyngioma (Multiple cystic) which elevates the floor of the third ventricle and shows hydrocephalus.

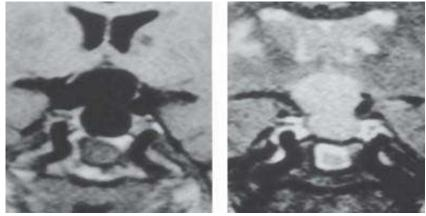

T1WI and T2W2 coronal view images of MRI revealed supra-sellar homogeneous ovoid mass-Rathke's cleft cyst, low intensity in T1WI, and high intensity in T_2WI .

Discussion:

Our study was carried out in the department of neurosurgery, Bangabandhu Sheikh Mujib Medical University (BSMMU), Dhaka, Bangladesh during the period of October 2007 to April 2009 to find out the relation between hydrocephalus with vertical dimension of the suprasellar nonpituitary space occupying lesions.The study subjects were 35 patients with suprasellar non-pituitary space occupying lesions. Their age range was between 5 to 65 years. Mean age was 19.18 years. The highest incidence was craniopharyngioma in the age group of 0 to 10 years, that means these tumours mostly occur in children which is similar to Erain et al. 2005⁸ study. Median age of craniopharyngioma was 18.87 years, because most of the patients came to hospital in advanced stage. Majority of suprasellar meningioma was seen in 21 to 30 years age group, glioma in 0 to 10 years age group of patients. Only one Rathke's cleft cyst was found and his age was 21 years. The male to female ratio was 2.18 to 1 in this series, probably due to fact that the male bed number of the department of neurosurgery, BSMMU, is two times greater than that of female and males are more privileged in our society. In our series craniopharyngiomas were found in highest number (74.29%) then suprasellar meningiomas (17.14%),suprasellar gliomas (5.71%) and Rathke's cleft cyst (2.86%). Headache, visual disturbances. endocrine abnormalities and vomiting were the most common clinical presentations for suprasellar space occupying lesions. In our study, headache was more than 90%, visual disturbance was 74.28%, endocrine abnormality was 62.86% and vomiting was

71.43%, which is almost similar to Halac and Zimmerman, 2005 study⁹. Vertical dimension was measured from midsagittal sections of MRI and CT scan (sagittal section). Upward growth of the suprasellar non-pituitary space occupying lesions elevate the floor of the third ventricle, obstruct the foramen of Monro and leads to hydrocephalus. In our series vertical dimension of more than 4cm was in 25 (71.53%) cases and less than 4cm was in 10 cases (28.57%). 21 out of 25 and 4 out of 10 cases presented as symptomatic HCP. 60% patients of craniopharyngiomas presented with HCP which was nearly similar with the study of Hukin et al. 2005¹⁰. They reported incidence of HCP

in their series was 57%. 5.71% suprasellar meingiomas, and 5.71% suprasellar gliomas presented with HCP. Over all HCP was present in 71.42% and absent in 28.58% of cases. This is due to fact that the patient came to the hospital with late presentation and took more time for confirmation of the diagnosis in our country. Most of the patients had difficulty to afford expenses for investigations like CT scan or MRI. Though very few studies reported relation between HCP and suprasellar nonpituitary space occupying lesions.Ershahin et al. 20058 reported that if craniopharyngiomas is >4cm in size, then HCP was present. In this series we found 21 cases out of 25 vertical dimension >4cm having presented with symptomatic HCP. 25 cases out of 35, presented with HCP in this study, which is a less significant association (p=0.01 in 95% confidence limit) between hydrocephalus and upward growth of suprasellar nonpituitary space occupying lesions.

Conclusion:

In our study we found that there is a significant relation between hydrocephalus and vertical dimension of suprasellar nonpituitary space occupying lesions. Vertical dimension is the key factor for the development of symptomatic hydrocephalus. A patient with acute hydrocephalus has rapid deterioration of his/her vision. In this study we found most of the HCP was developed when vertical dimension was larger than 4cm. So, upward growth of suprasellar space occupying lesions is

the important factor for patients prognosis.

Recomendations:

- 1. There should be appropriate referral system.
- There should be adequate facilities to diagnose suprasellar space occupying lesions and its risk factor in the primary level hospitals that will help the patients for early treatment and decrease the morbidity and mortality rate.
- 3. A large sample study with fixed time interval between initial symptom and presentation should be done.

Limitations of the study:

- The study was carried out at a tertiary level specialized hospital. So, actual incidence and all types of cases were not represented.
- Sample size was small. So, it was not possible to generalize the findings of the study to reference populations.
- Randomization of the sample was not done. So, there may be a sample bias.
- All data were collected from the patients at the time of admission but there are variations of the time interval from the onset of symptoms and admission in the hospital between the patients.

References:

1. Beems, Tjemme, Grotenhuis, Andre J, Wesseling, Pieter. Meningioma of the Pituitary Stalk without Dural Attachment: Case Report and Review. *Neurosurgery online*, v1994; 45(6): 1474.

- Lukin RR, Tomsick TA, Alan CA. Neuroradiology of sellar and parasellar lesions with emphasis of computed tomography. *Clin Neusurg* 1976; 24: 118-28.
- Mehtah V, Black PM. Craniopharyngioma in adult. In: Youmans Neurological Surgery Winn HR (ed.), 5th edn, Saunders, USA, 2004; 2: p. 1210.
- Iglesias P, Macho PL, Diez JJ. Resolution of macroprolactinomainduced symptomatic hydrocephalus following cabergoline therapy. Age and aging 2004; 33(4): 410-2.
- Misra BK. Inracranial meningiomas, In: *Text book of neurosurgery*, Ramamurthi B and Tandon PN (eds), 2nd edn, BI Churchill Livingstone, New Delhi, 1996. pp. 1092-93.
- Islam O, Butt A, Abrahams J. Medscape's continually clinical reference, Retrieved March27, 2008, From http://emedicine.medscape. com/article/343629-overview.
- Osborn AG. Brain tumour and tumourlike masses: Classification and differential diagnosis. In: *Diagnostic Neuroradiology*, St.Louis: CV, Mosby, 1994. pp. 472-76.
- 8. Erahin Y, Yurtseven T, Özgiray E, Mutluer S. Craniopharyngiomas in

children: Turkey experience. *Childs Nerv Syst* 2005; 21(8-9): 766-72.

- Halac I, Zimmerman D. Endocrine manifestations of craniopharyngioma. *Childs Nerv Sys* 2005; 21(8-9): 640–8.
- Hukin J, Visser J, Sargent M, Goddard K, Fryer C, Steinbok P. Childhood craniopharyngioma: Vancouver experience. *Childs Nervous Syst* 2005; 21(8-9): 758– 65.

Fluxetine in Migraine Prophylaxis -A Prospective Study

SEHELLY JAHAN¹, SULTANA ALGIN²

Abstract

This was a prospective study done in outpatient department of Bangladesh Medical College from 1.1.06-1.12.08. Patients who met the criteria for migraine were included in this study. They were given cap fluxetine an antidepressant of SSRI group 20 mg daily. Patients were followed up for 6 months. Pain was assessed by universal pain assessment scale. Structured questionnaire were used to follow the improvement. Eight hundred & seventy five patients completed the study. Fluxetine showed significant improvement in both severity and frequency of migrainous attack.

Introduction

Migraine is painful condition а characterized by periodic intense headache occupying one or both side of the head often accompanied by vomiting. photophobia and phonophobia, continuing for 4-72 hours¹. Its prevalence is about 11% and females are affected more (about 15-18%) and males are about 6%^{2,3,4}. The median frequency of attack is 1.5 per month and median duration is 24 hrs². Classic migraine is associated with aura, usually runs in the family in about 60-80% and common migraine without aura, is less frequent in the family. Migraine reduces in severity or may

In addition to being an important cause of pain and suffering, migraine shares a significant portion of medical cost, and loss of productivity. Some study showed lost of productivity of 313 dollars per attack with annual cost of 3309 dollers per sufferer in USA. Total medical cost was about one billion dollar in USA for treating this condition in 1994⁵⁻⁷.

Although pathophysiology of migraine is not well understood, vasoconstriction followed by vasodialation was the 1st possible explanation for migraine⁸. Cortical spreading depression leading to suppression of neurological activity in an area of cortex results in failure of brain ion homeostasis & efflux of excitatory amino acid9. The theory of hyperexcitability to stress and other triggers results in abnormal chemistry of brain. Migraine patients have chronically low systemic 5 HT predisposing them to migrainous headache. Stimulation of vascular 5HT-1 receptors probably located in the dural vascular bed may alleviate headache. Stimulation of these yet unidentified receptors result in vasoconstriction, inhibiting depolarization of sensory perivascular afferents within the trigemino -vascular system & thus stopping headache¹⁰. High oestrogen level interacts with serotonin transport system,

compromising serotonin transport

^{1.} Associate Professor, Department of Neurology, Bangladesh Medical College, Dhaka, Bangladesh.

^{2.} Assistant Professor, Department of Psychiatry, Bangabandhu Sheikh Mujib Medical University, Dhaka, Bangladesh.

disappear during menopause¹.

system can explain increased frequency of attacks during child bearing age . Stress leads to sympathetic over activity and increased attack¹¹.

Preventive therapy should be introduced when more than two attacks occur per month with disability lasting three or more days per month, failure or contraindication or adverse events of abortive treatment, use of abortive medication more than twice per week and uncommon migraine conditions with prolonged aura.

The goal of preventive therapy is to improve patients quality of life by reducing migraine frequency, severity and duration and by increasing the responsiveness of acute migraine therapy.

A full therapeutic trial may take 2-6 months .After successful therapy migraine should be reduced by 50% or more, then the medication should be continued for 6-12 months, then discontinuation of therapy may be considered¹².

Fluxetine is an antidepressant of SSRI class and an approved drug for the treatment of depression. It acts by inhibiting reabsorption of serotonin. In a study by AAN determines a bidirectional association between depression and migraine. It is thought that some people are more susceptible to changes and abnormalities of serotonin regulation. Serotonin causes blood vessels in the head to contract and lowers pain threshold. Before a migraine episode serotonin becomes unusually high and during attack it becomes very low leading to vascular dilatation and pain .

Most drug treatment influence serotonin level in some way.

Fluxetine is the third most prescribed antidepressant in USA in 2007¹³. Fluxetine was shown to be effective for depression in a 6 weeks long double blind controlled trial showed alleviation of anxiety and improved sleep. It is better than placebo for the prevention of recurrence¹⁴.

Materials and Methods:

It is an open prospective study done in the Neurology OPD of Bangladesh medical college from 1.1.06-1.12.08. All patients undergone proper physical examination along with thorough neurological examination. Routine investigations including blood and urine examinations were done to exclude any systemic infection. Eight hundred and seventy five (875) patients completed the study. 23 patients left the study due to intolerability of the drug. Structured questionnaire was used .Patients were prescribed to take fluxetine 20 mg daily and advised to attend the OPD after one month, first visit, 2nd visit after two months and last visit after six months. Pain was assessed by universal pain assessment tool.

Inclusion Criteria

- Patients who met the criteria for migraine were included in this study.
- (2) Patient of all ages and both sexes.

Exclusion Criteria

- (1) Any patient having focal neurological deficit or optic fundui abnormality.
- (2) Any patient having uncontrolled hypertension, ischemic heart disease, nephropathy, heart failure and hepatic impairment.

(3) Any patient having any evidence of any systemic infection.

Observation and Results Among 875 patients 48.34%(n-423) patients were between 21-30 years of age (Table-I), 67.54% (n-591) patients were female (Table-I). Housewives were mostly affected (Table-II), 55.08 % (n-482). Sleep disturbance was present in 59.77% (n-523) cases (Table-III). Duration of pain varied from 4-72 hours (Table-IV), mostly occurred more than 24 hours in 64% of cases (n-560) & frequency of pain was more than 3 attacks per month in 49.71% (n-435) of cases. Aura was present in only 9.4% (n-83), vomiting was present in 72.11% (n-631), photophobia was present in 77.48% (n-678) of patients. 211 (35.70%) patients out of 591 were using contraceptive pills or injection (Table-III). Stress affected most patients (Table-IV) as precipitating factor (82.62%, n-723). Journey and hot environment affected more than 70% of patients .There was gradual improvement in patient who were continuing the medication .After one month frequency reduced to 16% and duration reduced to 23.09%. In the 3rd month duration reduced to 48.54% and frequency reduced to 32.56%. After 6 months duration reduced to 68% and frequency reduced upto 79.40%.

	T - 1, 1, - 11	
Female	591	67.54
Male	284	32.45
Sex		
>50	20	2.28
41-50	68	7.77
31-40	109	12.45
21-30	423	48.34

	Table -II				
Distribution of patints with occupational					
sig	nificance (n-87	5)			
Occupation	Number	%			
Housewife	482	55.08			
Student	263	30.05			
Service	53	6.05			
Business	35	4			
Teacher	27	3.08			
Driver	18	2.05			
Table-III					
Distribution of patients with					
predisposing factors (n-875)					
Sleep	Num3ber	%			
disturbance					

disturbance		
Present	523	59.77
Absent	352	40.22
Contraceptive pill/i (n=591)	nj 211	35.70

Demograph	Distrib charact		
Age in years	Number	Percentage	Characteri
	(n-875)		Duration
<20	255	29.14	of pain

Table-IV					
Distribution of patients with					
characteristics of pain (n-875)					
Characteristics of pain		Numbe	er %		
Duration	<24hrs	180	20.57		
of pain	>24hrs	560	64		

	>48hrs	135	15.42
Photophobia	Present	678	77.48
	Absent	192	21.94
Frequency of pain	>2 attack per month	239	27.31
	>3 attack per month	435	49.71
	>4 attack per month	201	22.97
Aura	Present	83	9.4
	Absent	792	90.51
Vomiting	Present	631	72.11
	Absent	244	7.88
			23

Table-V

Distribution of patients with precipitating factors (n-875)

	Number	%		
Stress	723	82.62		
Journey	633	72.34		
Environmental change-				
Hot	659	75.31		
Cold	216	24.68		
Premenstrual	202	34.17		
Food	79	9.02		
Table-VI				

Distribution of patients with side effects				
of fluxetine (n-23)				
%				
65.21				
34.78				

Discussion

Migraine sufferers were five times more likely to develop major depression in a study conducted by the Henry Ford Health system. Those who started the study with depression were three times to develop migraine. BRESLAU and colleagues interviewed 496 adults with migraine and followed up for two years, concluded that both disorders are biologically linked and suggested to look for another while treating one¹⁵. Tyramine test revealed presence of major depression in 16 patients among 40 migraine patients¹⁶.

case controlled study with 141 А migrainers and 109 control, stress was using perceived measured stress questionnaire and anxietv and depression using hospital anxiety and depression scale. Results indicated that stress and anxiety were higher in migraine group and were above clinical level. Stress is a primordial factor in the triggering and perpetuation of migraine attacks. So, it is necessary to manage to improve daily life stress of migrainers¹⁷. Another study revealed depression by Beck Depression Inventory in episodic and transformed or chronic migraine when analyzed qualitatively by dependence analysis¹⁸. In another study among 37 males (36.27%), and 65 females (67.7%), 45.9% patients showed depression with migraine. Life time prevalence of major depression is about three times higher in migraine than control¹⁹. As migraine headache is linked to anxiety and depression the condition may share common biological causation. Serotonin agonists may be used to combat depression and thereby migraine²⁰.

Another report involving 1032 patients in headache clinic in USA, 90% diagnosed as migraine and found that depression is more than 32 fold in patients with severe migraine²¹. Few studies showed effectiveness of fluxetine in alleviation of migraine as well as depression. A double blind study done in headache centre, neurological institute, 2nd university of Naples Italia followed up 52 patients for 6 months. Total pain index showed significant reduction (p<.05) of pain starting from 3rd month²². Another double blind study done in the department of psychiatry in Lousiana state university school of medicine, Shrevepor; followed up patients for 8 weeks, obtained migraine headache score showed significant reduction of headache score starting from 3-4 weeks of treatment²³. Another small study (n-18) showed useful in migraine⁵. fluxetine is SFluxetine were used in 65 patients in double blind placebo a phase-II controlled study showed reduction of 1.7 attacks per 28 days or 52% on active therapy than placebo and statistically significant in 2nd month (F= 4.93; 4th p=0.033) and on month (F=4.55;p=0.04). There was no serious side effect²⁴. The possible efficacy of fluxetine in migraine prophylaxis was supported by an open trial. In September 19,1995 Sepracor announced results of phase-II study of S- fluxetine for prevention of migraine. The study demonstrated a statistically significant decrease in attack frequency by Fluxetine. These results were presented on September 17th 1995 at 7th international headache congress in Toronto, Canada .These double blind placebo controlled study were

conducted parallelly in 3 sites of UK. All patients received placebo for 1st 4 weeks, following that patients were divided into two groups. One group was having placebo and another group was getting fluxetine 40 mg daily for 12 weeks.

Conclusion

Though fluxetine is not approved by FDA, it is found to be effective by many clinical concensus²⁵. Review of literature showed fluxetine is the only SSRI studied for prophylaxis of migraine²⁶. Most of other drugs used for prophylaxis of migraine should be used with caution for there side effects like cardiovascular problems, aplastic anaemia, foetal abnormality etc., at least sleepiness is a troublesome complaint for many persons including drivers.On the other hand depression is biologically correlated to migraine, it might be useful to try to combat depression to get rid of migraine. Fluxetine has got no known dangerous side effect. So, it needs larger study to find out the efficacy and possible side effects of fluxetine.

References

- 1. Lipton RB, Silberstein SD, Saper JR, Bigal ME, Goadsby PJ. Neurology 2003; 60(7): 1064-70.
- 2. Stewart WF, Lipton RB. Prevalence of migraine Headache in the United States. JAMA 1992; 267(1): 64.
- Rasmussen BK, Olesen J. Symptomatic and non-symptomatic headache in a general population. Neurology 1992; 42(6): 225-31.
- 4. Steiner TJ, Stewart WF, Kolodner K, Liberman J, Lipton RB.

Epidemiology of migraine in England. CEPHALALGIA 1999; 19: 305-6.

- 5. Edmeads J, Mackell JA. The economic impact of migraine: an analysis of direct and indirect costs. Headache 2002; 42(6): 501-9.
- Gerth WC, Carides GW, Dasbach EJ, Visser WH, Santanello NC. The multinational impact of migraine symptoms on healthcare utilization and work loss. Pharmaco economics 2001; 19(2): 197-206.
- Hu XH, Markson E, Lipton RB, Stewart WF, Berger ML. Burden of migraine in the Unite States: disability and economic costs. Arch Intern Med 1999; 159(78): 813-26.
- Spierings EL. Phathogenesis of the migraine attack. Cin J Pain 2003; 19(4): 255-62.
- Lauritzen M. Cortical spreading depression in migraine. Cephalalgia 2001; 21(7): 757-60.

25

- 10. Micheal d'Ferrai. Cephalalgia. Published online. 2002; 113: 151-65.
- Kasper DI, Braunwald E, Fauci AS, Hauser SL, Longo DL & Jameson JL. Harrison's Principles of Internal Medicine. Eds. 16th edition. McGrawHill Medical Publishing Division. New York. 2005; pp. 1891-5
- Gray RN, Goslin RE, McCrory DC, Eberlein K, Tulsky J. Drug treatments for the prevention of migraine headache (Technical Review 2.3).

- After sartline % Escitalpram, Top 200 Generic drugs by units in 2007. Drug topics, retrieved on 2008-03-30.
- 14. Eli Lilly. Prozac Prescribing information 2007-06-21 retrieved on 2008-01-09.
- 15. PT Stuff. Psychology Today May 01 2003 & reviewed on Oct. 16 2007.
- Jarman J, Fernandez M, Davies PT, Glover V, Steiner TJ. Thompson C, et al. High incidence of endogenous depression in migraine: confirmation by tyramine test. J Neurol Neurosurgery Psychiatry 1990; 53 (7): 573-5.
- Wacogne C, Lacoste JP, Guillibert E, Hugues FC, Le Jeunne C. Stress, anxiety, depression and migraine. Cephalalgia 2003 ; 23(6) : 451-5.
- Carlos BGJ, Paulo CJ, Antonio CJ, Antonio TW. Depression and migraine. Arquivos de NeuroPsiquiatrial ISSN 0004-282 X 2004 ;I 52 : pp. 774.
- Breslau N, Schultz LR, Stewart WF. Headache and major depression. Neurology 1994; 44 [10 Suppl 7]: S1722.
- Joan A. Depression, migraine show strong but unexpected link.
 Psychiatric news 2006; 41(1): 32.
- Tietjen GE, Brandes JL, Digres KB. Baggales S, Martin V, Recobert A, et al. High prevalence of somatic symptoms and depression in women with disabling chronic headache. Neurology 2007; 68: 134-40.

- Colucci AC, Vincenzo P, Teresa M, Edoardo G, Vincenza A, Antonio N. Fluoxetin for migraine prophylaxis: a double-blind trial. Headache: the Journal of Head and Face Pain 1999; 39 (10): 716-9(4).
- Adly C, Straumanis J, Chesson A. Fluoxetine prophylaxis of migraine. Headache 1992; 32(2): 101-4.
- Kaniecki r, Lucas S. Treatment of primary headache: preventive treatment of migraine: Standards of care for headache diagnosis & treatment. National Headache Foundation 2004: 40-52.
- Steiner TJ, Ahmed F, Findley IJ. SFluoxetine in prophylaxis of migraine: a phase – II double blind randomized placebo controlled study. Cephalalgia 1998; 18: 238-86.
- Oguzhanoglu A, Sahiner T, Kurt T, Akalin O. Use of amitriptyline and fluoxetine in prophylaxis of migraine and tension-type headache, Cephalalgia 1999 ; 19(5): 531-2.